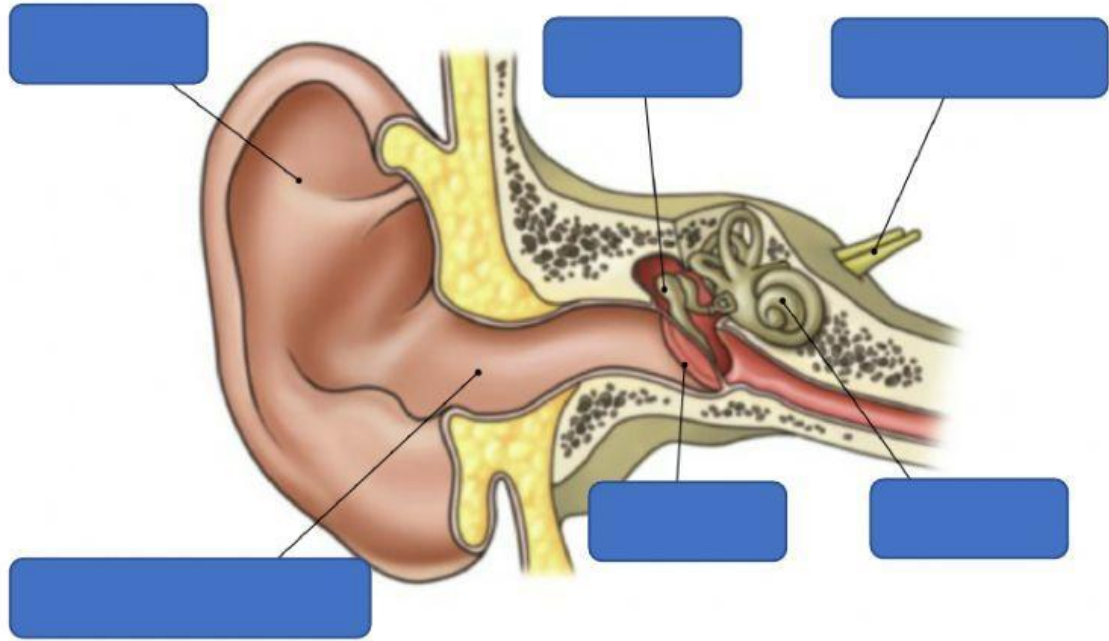
CONDUCTO AUDITIVO CARACOL HUESECILLOS

TÍMPANO NERVIO AUDITIVO OREJA

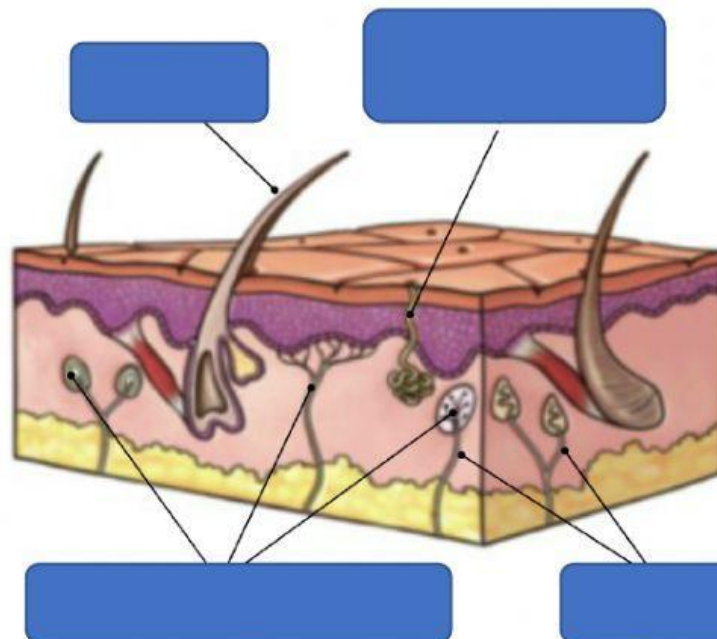

NERVIOS

VELLO

GLÁNDULAS SUDORÍPARAS

RECEPTORES DEL TACTO

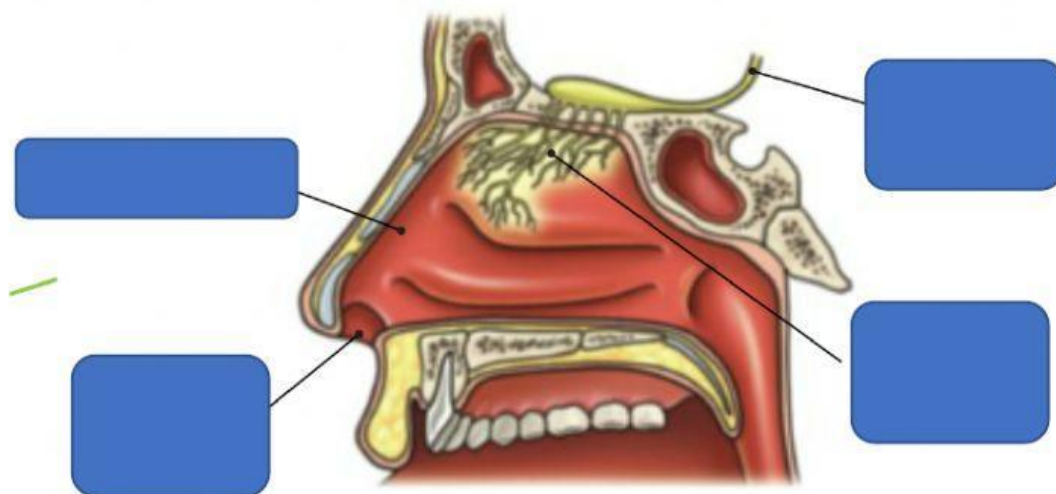

PITUITARIA AMARILLA.

ORIFICIO NASAL.

FOSA NASAL.

NERVIO OLFATIVO



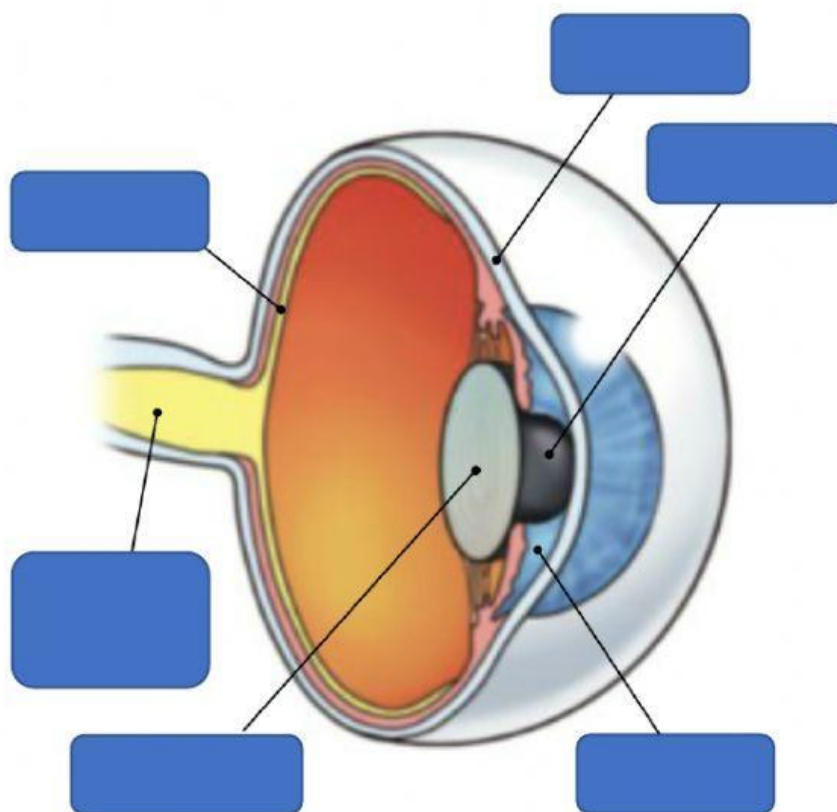

PUPILA

RETINA

CÓRNEA

NERVO ÓPTICO

CRISTALINO

IRIS