E. Intestines





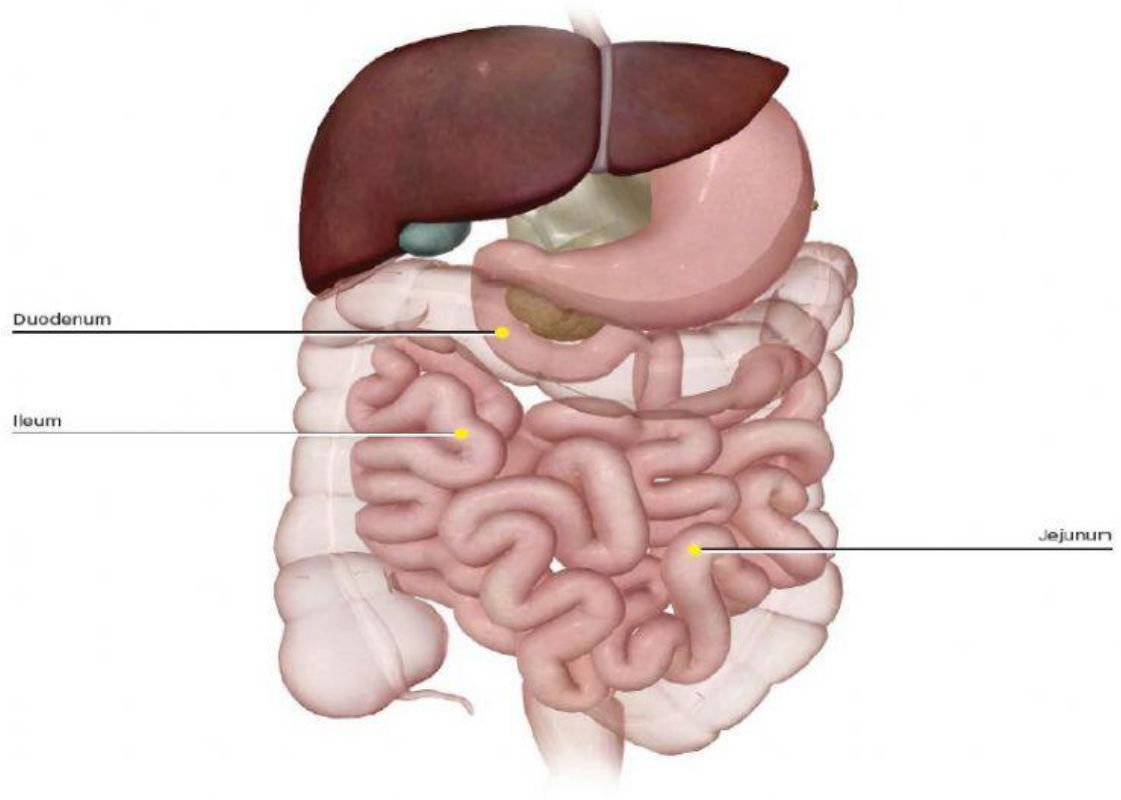

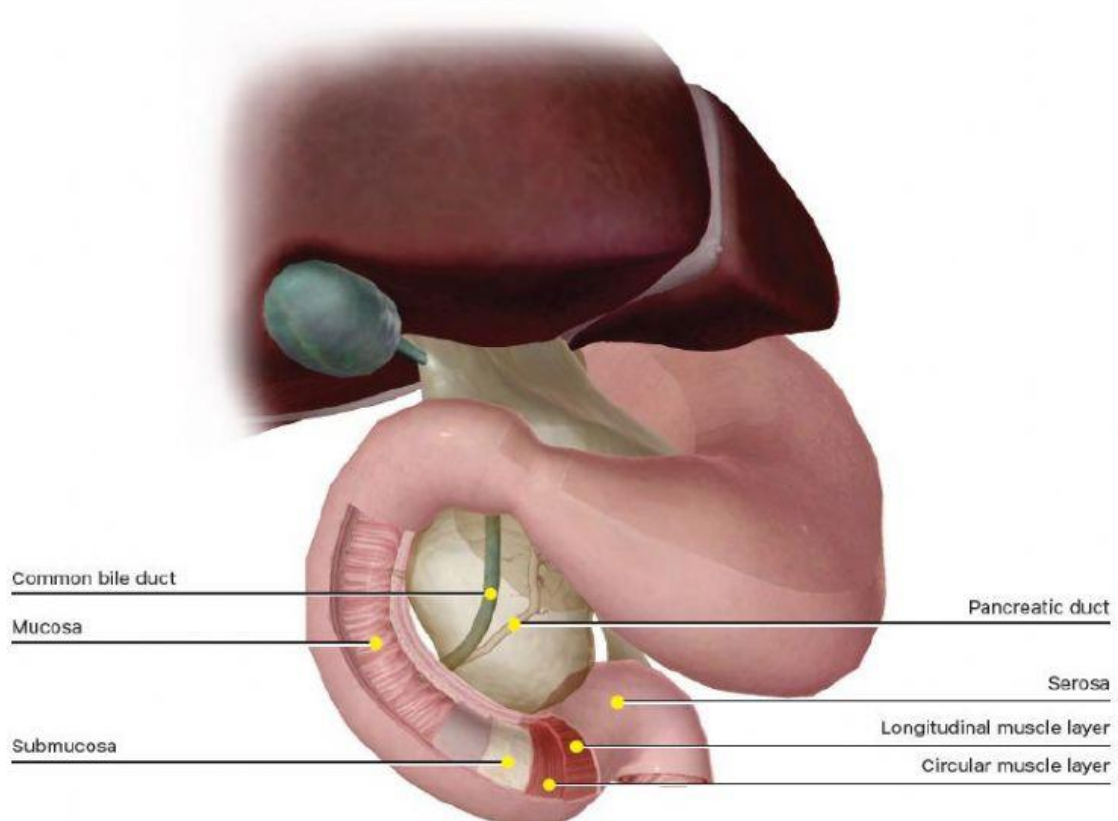

Describe the following

a. **Serosa**

b. **Longitudinal muscle layer**

c. **Circular muscle layer**

d. **Submucosa**

e. **Mucosa**

4. Which is the shortest section of the small intestine?

5. Which is the longest section of the small intestine?





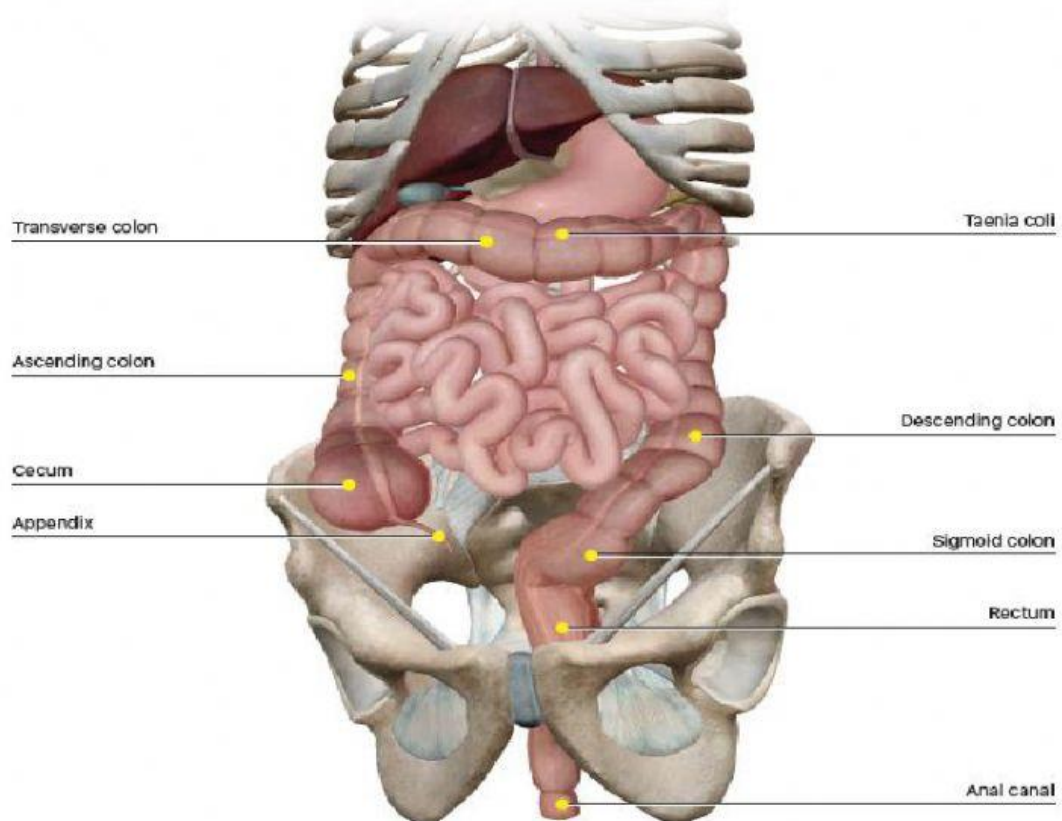

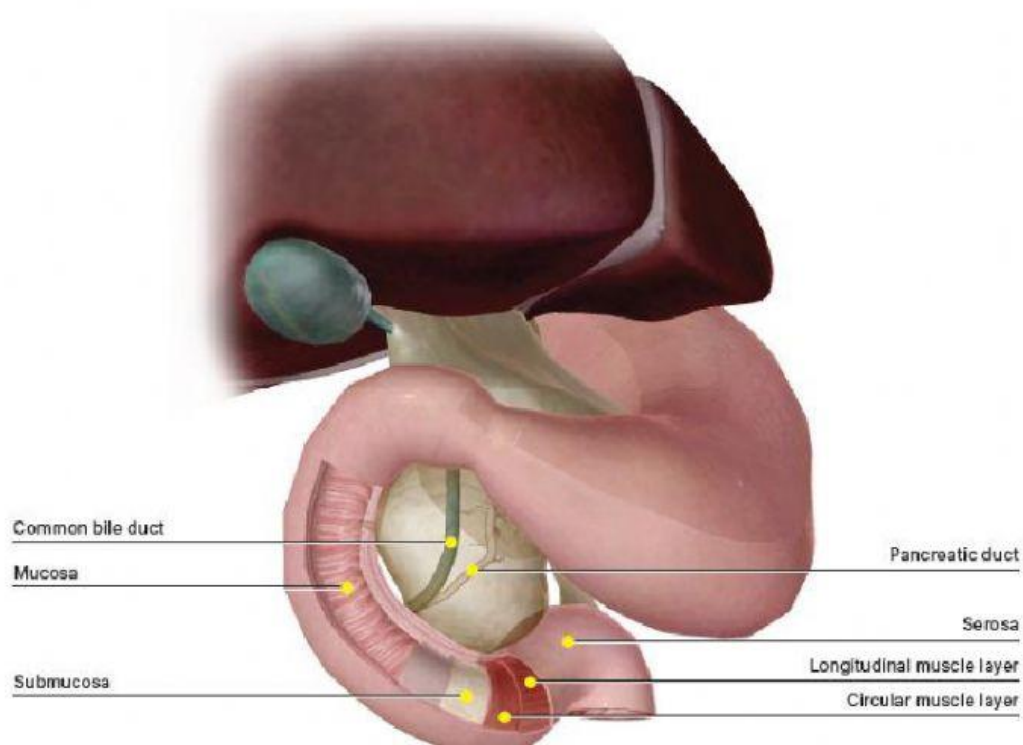

Describe the following

a. **Serosa**

b. **Longitudinal muscle layer**

c. **Circular muscle layer**

d. **Submucosa**

e. **Mucosa**

4. Which is the shortest section of the small intestine?

5. Which is the longest section of the small intestine?



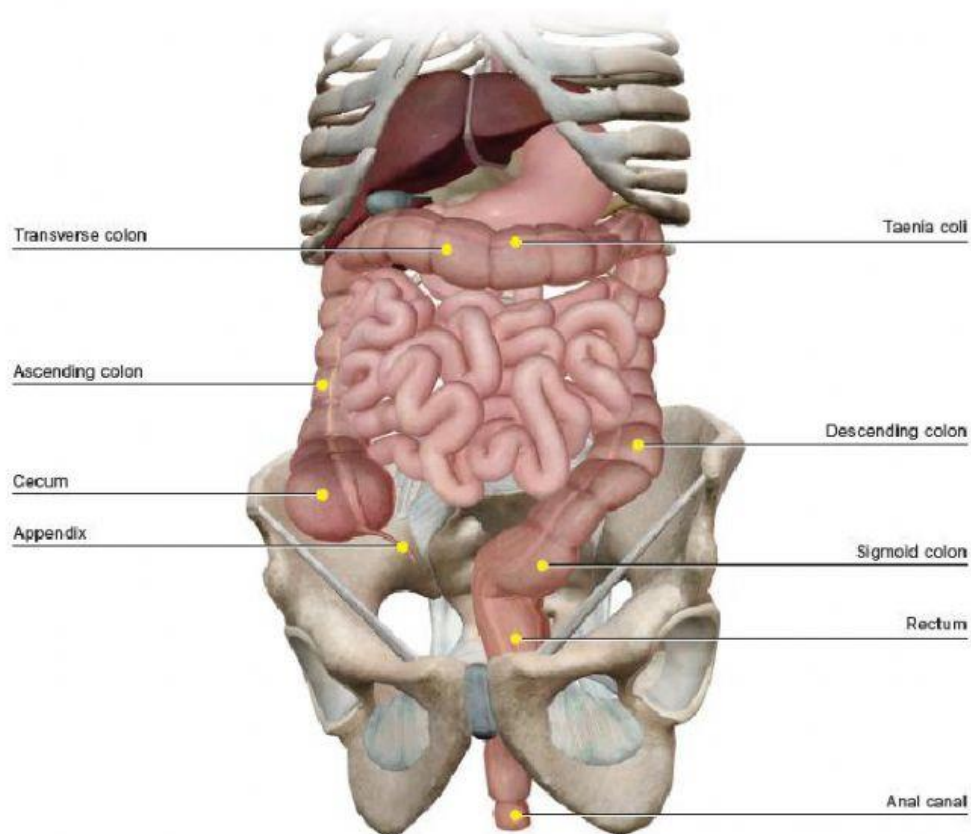

Describe the following

a. Cecum

b. Appendix

c. Ascending colon

d. Transverse colon

e. **Descending colon**

f. **Sigmoid colon**

g. **Rectum**

h. **Anal canal**

8. Bands of smooth muscle called **taenia coli** extend along the surface of the large intestine. What is the function of the taenia coli?

9. The transverse colon is aligned with the greater _____ of the stomach.