HUESOS DE LA COLUMNA VERTEBRAL Y EL TRONCO



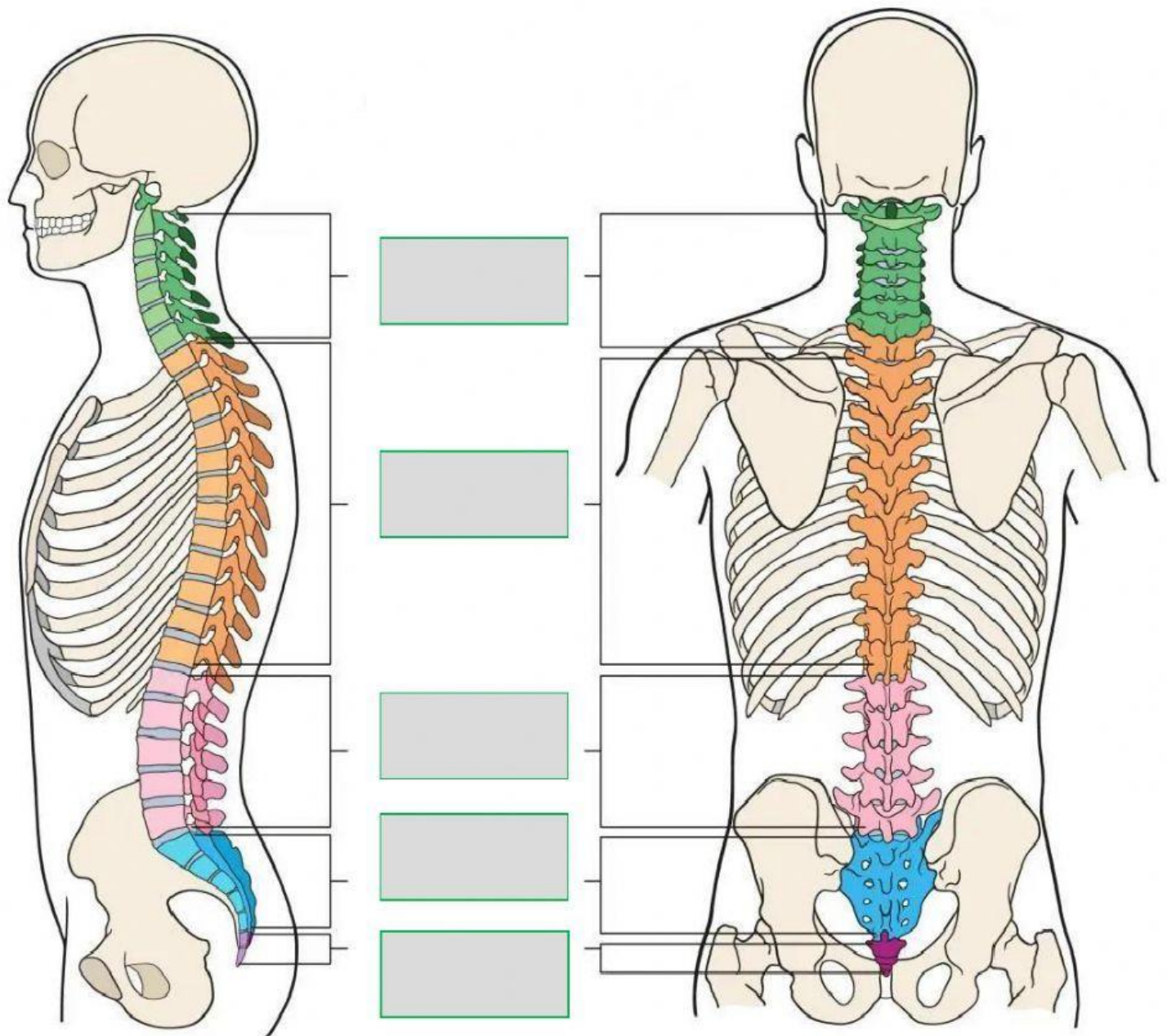

VÉRTEBRAS
TORÁCICAS

VÉRTEBRAS
LUMBARES

VÉRTEBRAS
SACRAS

VÉRTEBRAS
CERVICALES

VÉRTEBRAS
COCCÍGEAS

PROFE EVE



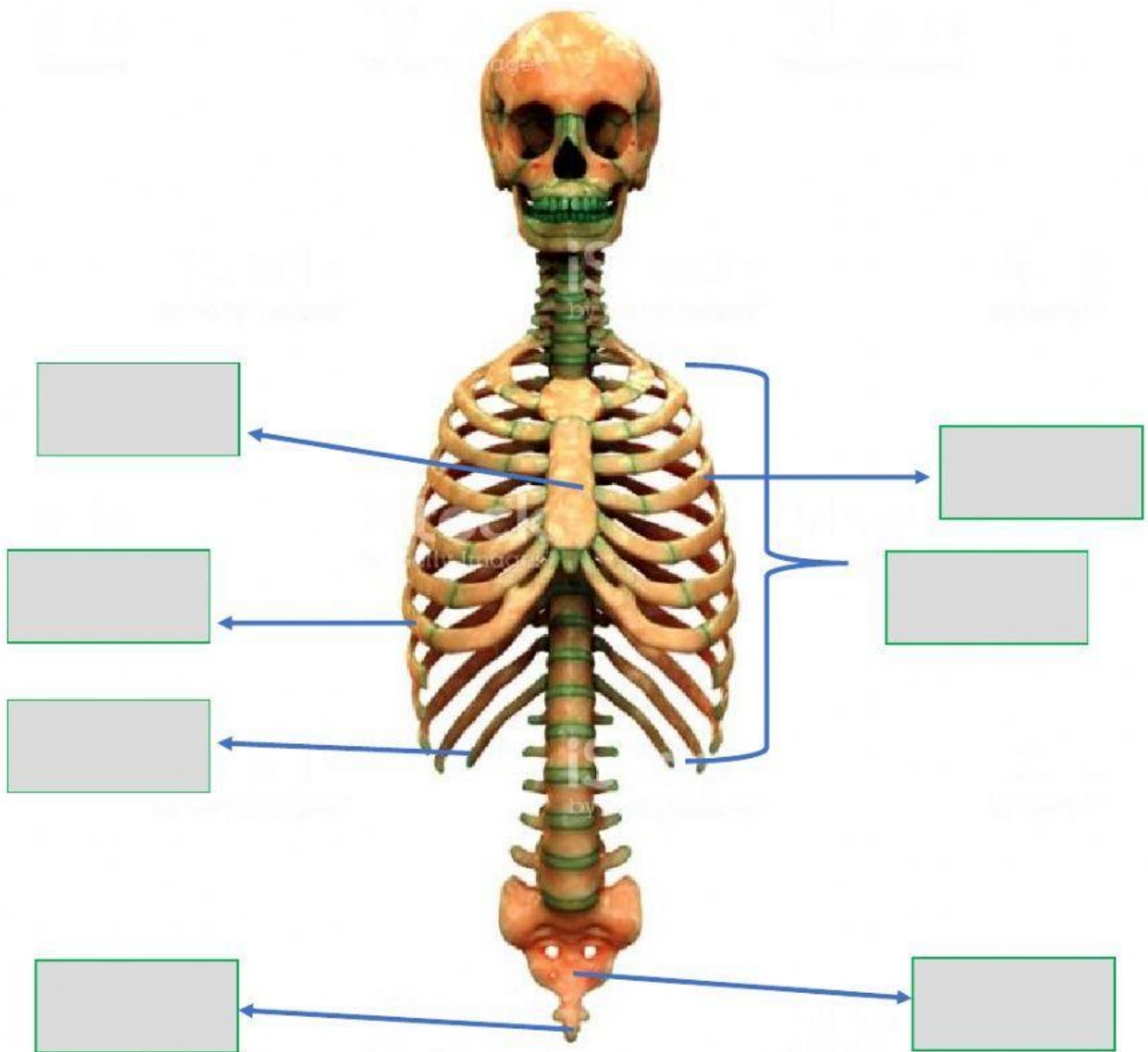

PROFE EVE