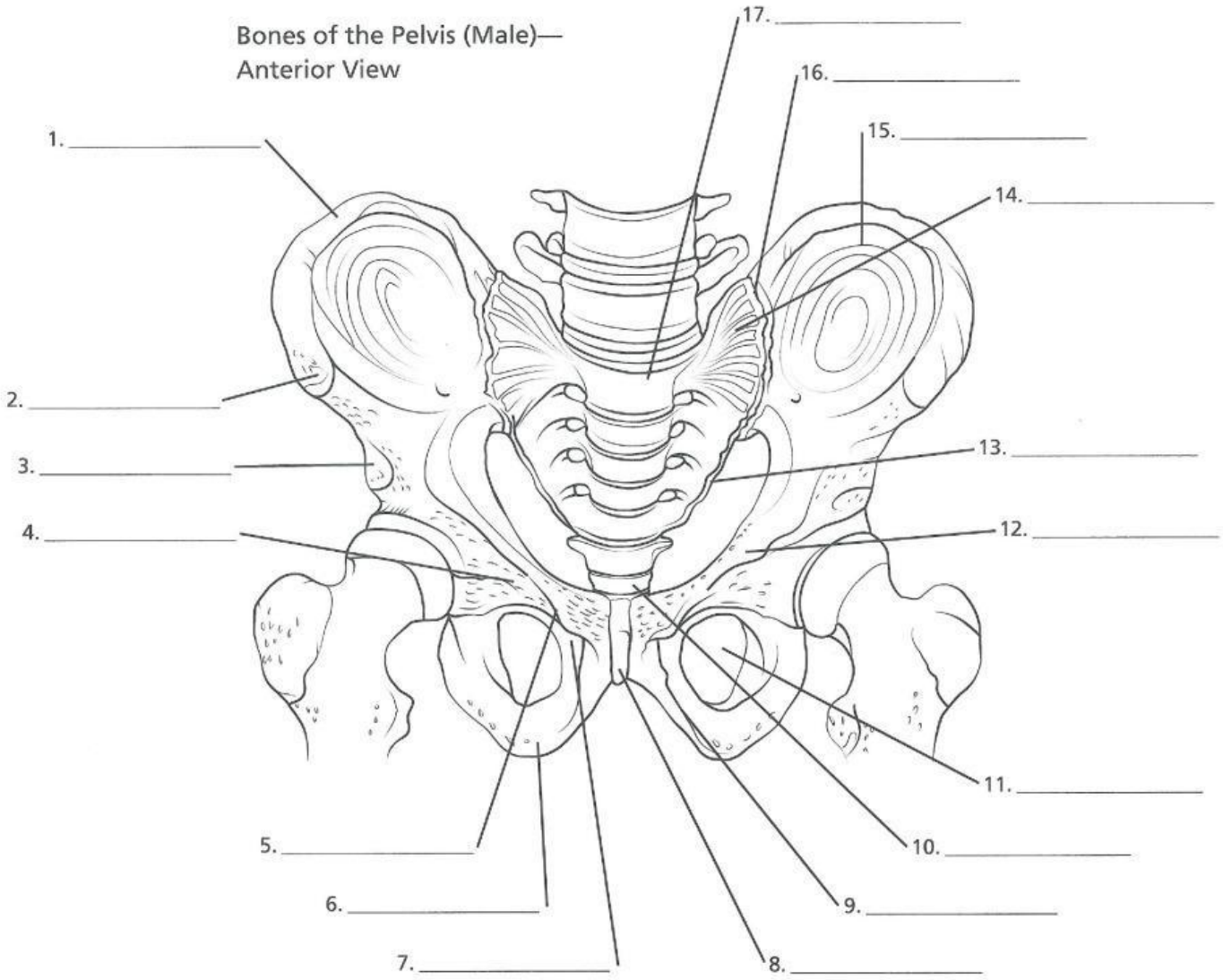
Bones of the Pelvis



Answers

1. Iliac crest, 2. Anterior superior iliac spine, 3. Anterior inferior iliac spine, 4. Superior public ramus, 5. Pectineal line, 6. Ischium, 7. Public tubercle, 8. Public symphysis, 9. Inferior public ramus, 10. Coccyx, 11. Obturator foramen, 12. Iliopectineal eminence, 13. Sacrum, 14. Alar part of sacrum, 15. Ilium, 16. Sacroiliac joint, 17. Sacral promontory

LIVEWORKSHEETS