Bones of the Wrist and Hand

Bones of the
Wrist and Hand—
Dorsal View



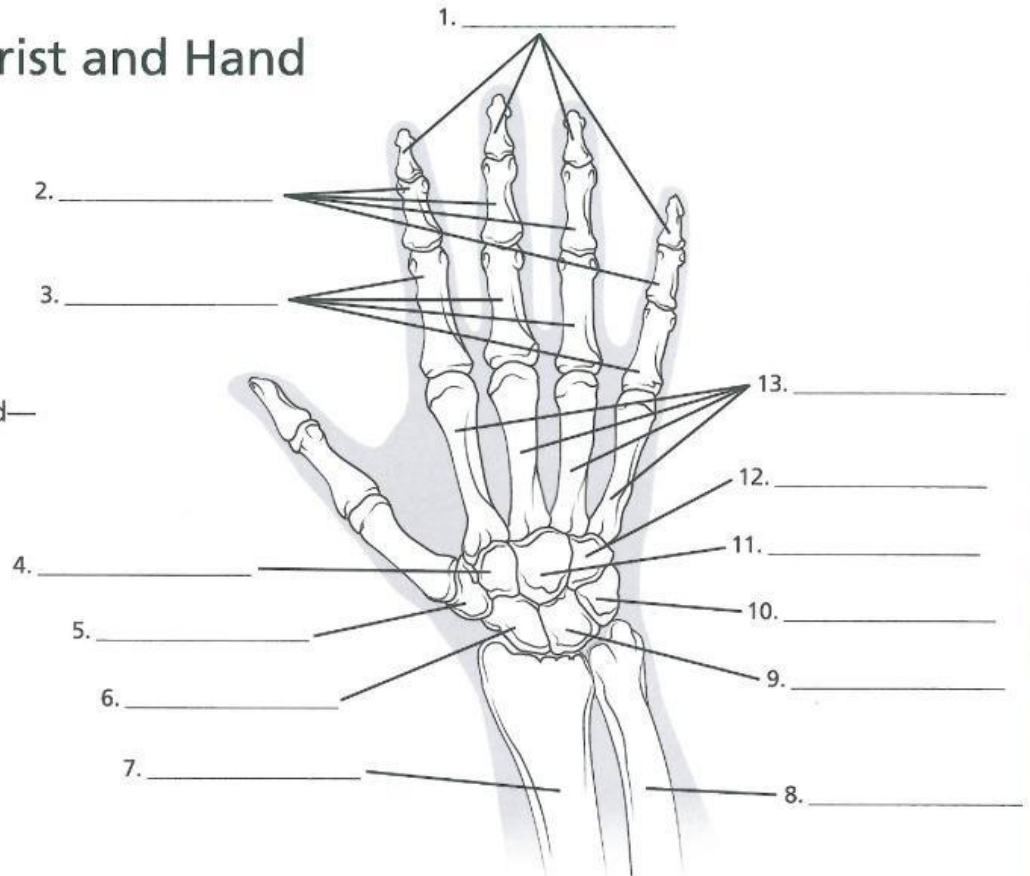

Bones of the
Wrist and Hand—
Palmar (Ventral) View



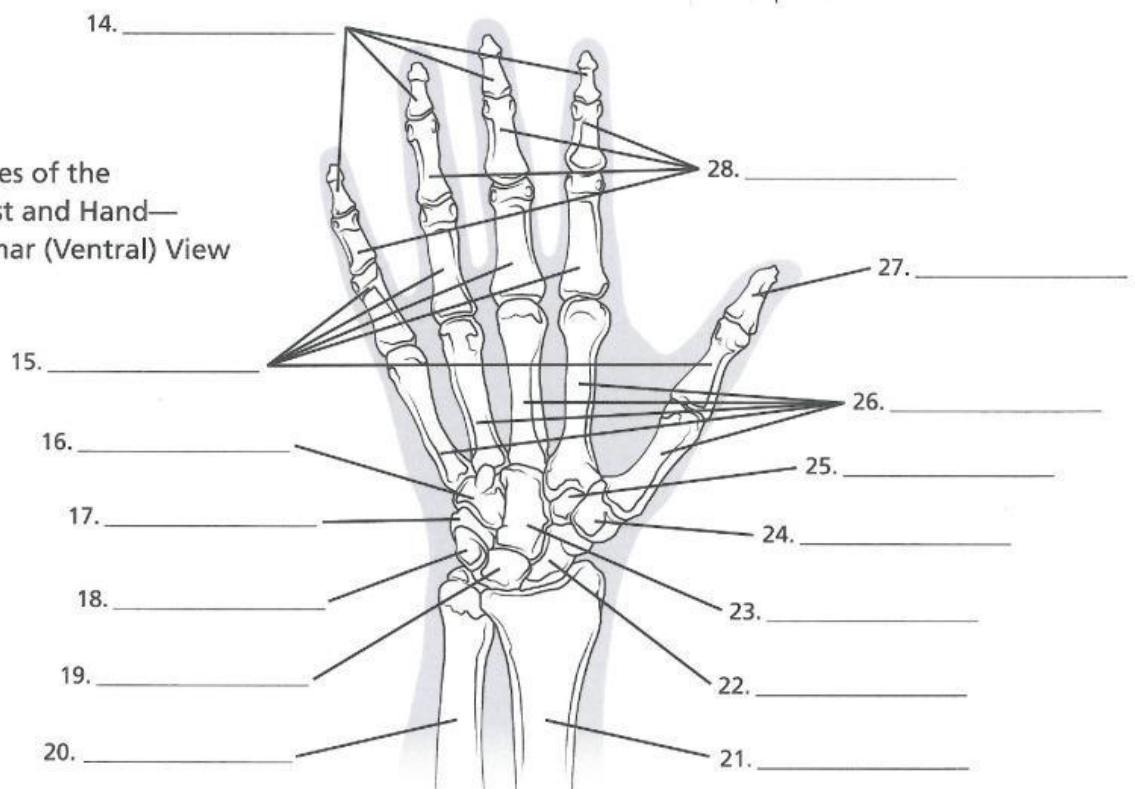

Answers

1. Distal phalanx of thumb, 2. Middle phalanx of thumb, 3. Proximal phalanx of thumb, 4. Scaphoid, 5. Trapezoid, 6. Trapezium, 7. Radius, 8. Ulna, 9. Lunate, 10. Triquetrum, 11. Pisiform, 12. Hamate, 13. Metacarpal bones, 14. Distal phalanx of thumb, 15. Distal phalanx of thumb, 16. Middle phalanx of thumb, 17. Proximal phalanx of thumb, 18. Scaphoid, 19. Trapezoid, 20. Trapezium, 21. Radius, 22. Ulna, 23. Lunate, 24. Triquetrum, 25. Pisiform, 26. Hamate, 27. Metacarpal bones, 28. Distal phalanx of thumb.