Bones of the Upper Limb

Shoulder Joint—Superior View



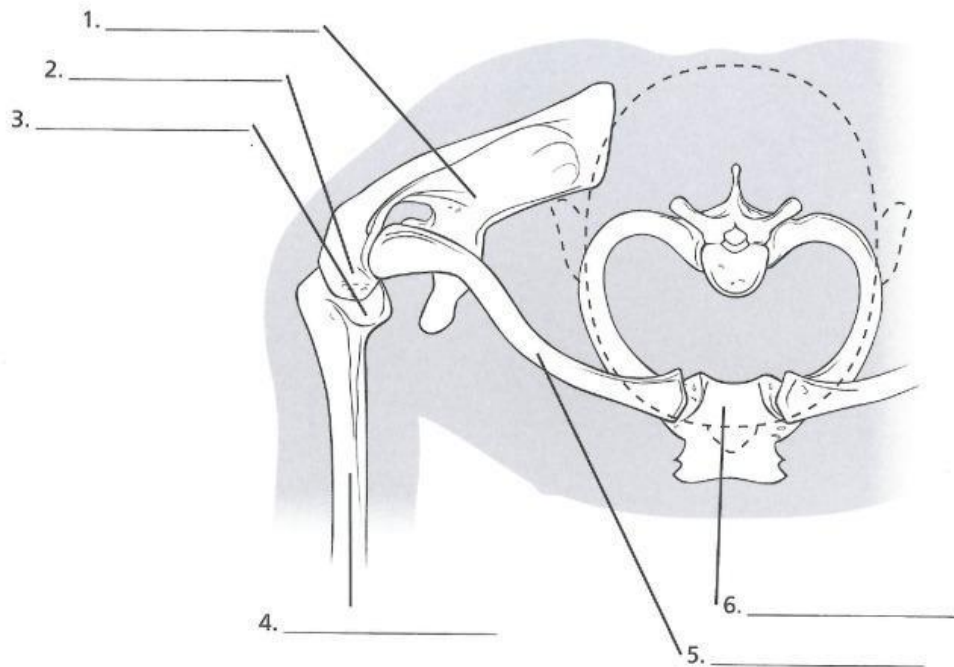

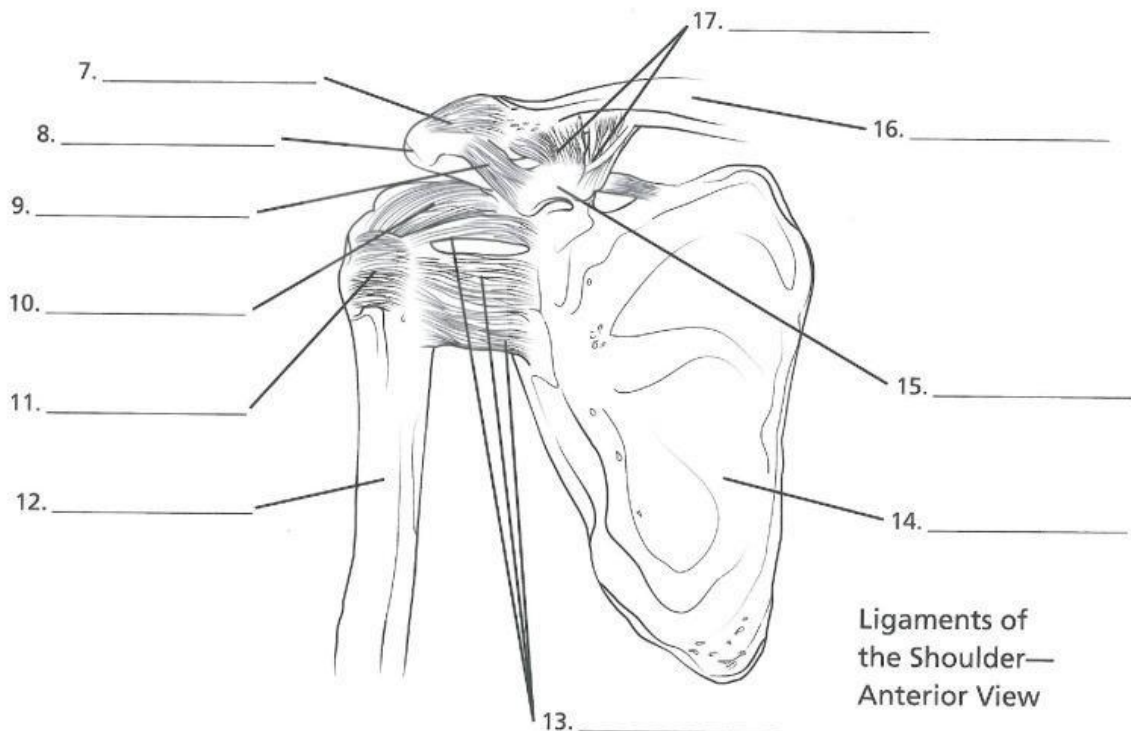

Ligaments of
the Shoulder—
Anterior View

Answers

1. Scapula, 2. Acromion, 3. Coracoclavicular ligament, 4. Shaft of humerus, 5. Head of humerus, 6. Coracoid process, 7. Clavicle, 8. Coracoclavicular ligament, 9. Coracoclavicular ligament, 10. Coracoclavicular ligament, 11. Transverse humeral ligament, 12. Shaft of humerus, 13. Glenohumeral ligament, 14. Scapula, 15. Coracoclavicular ligament, 16. Coracoid process, 17. Clavicle.