Bones of the Upper Limb



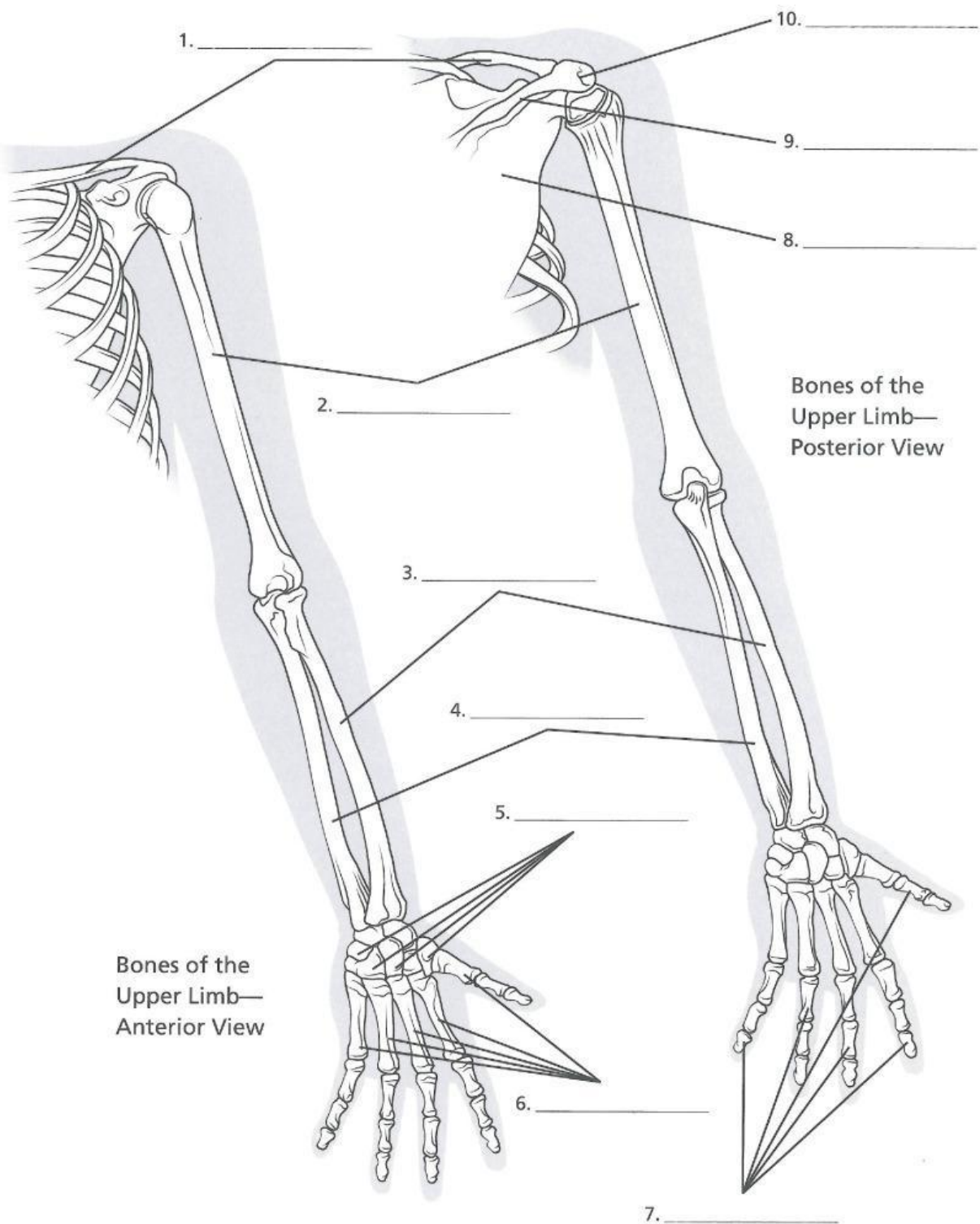

Bones of the
Upper Limb—
Anterior View

Bones of the
Upper Limb—
Posterior View

Answers

1. Clavicle, 2. Humerus, 3. Radius, 4. Ulna, 5. Carpals, 6. Metacarpals, 7. Phalanges, 8. Scapula, 9. Spine of scapula, 10. Acromion