Cage

Rib Cage—Anterior View



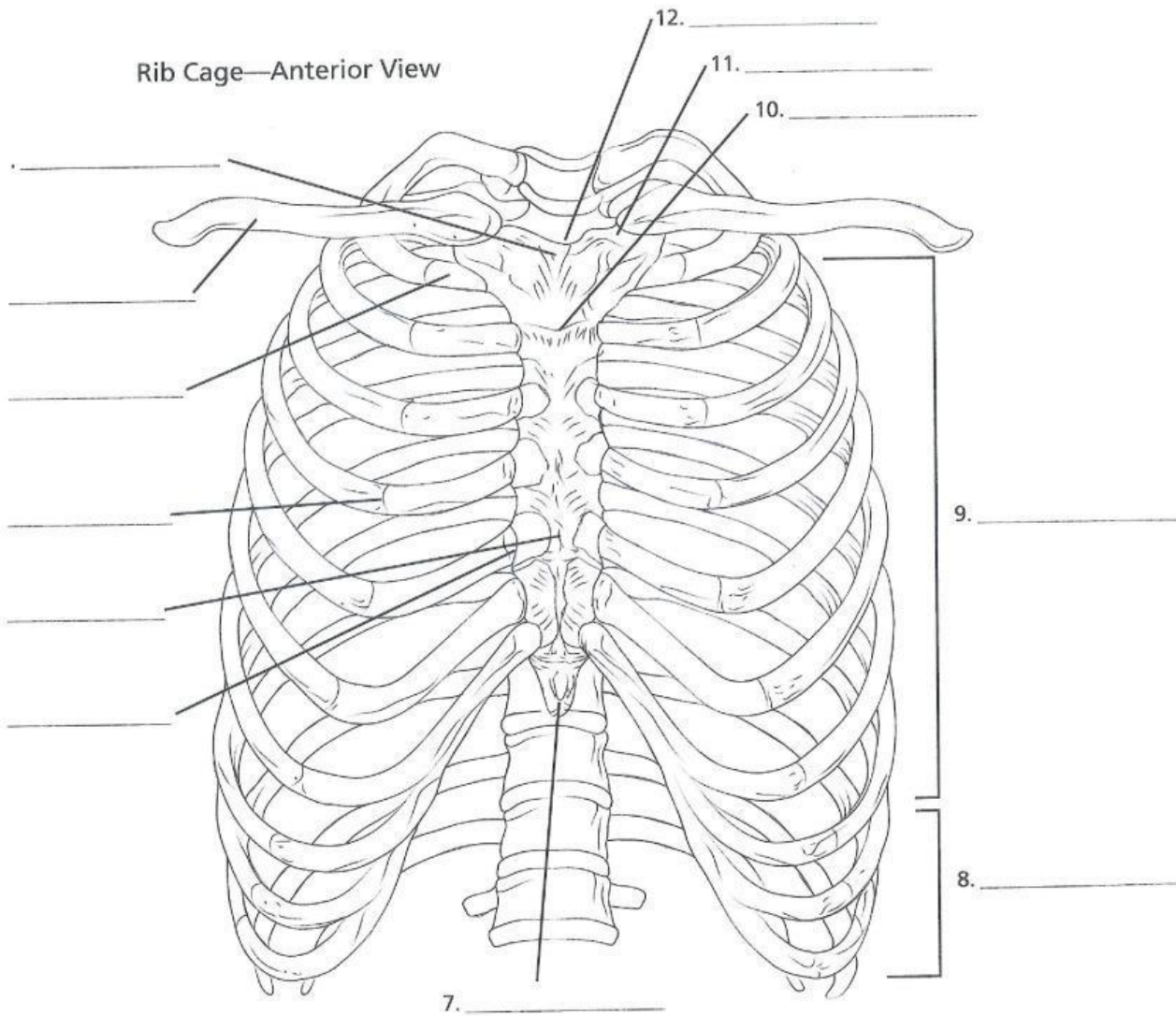

1. Manubrium of sternum, 2. Clavicle, 3. Costal cartilage, 4. Costochondral joint, 5. Body of sternum, 6. Sternocostal joint, 7. Xiphoid process of sternum, 8. False ribs (pairs 8-10), 9. True ribs (pairs 1-7), 10. Sternum, 11. Sternum angle, 12. Suprasternal (jugular) notch