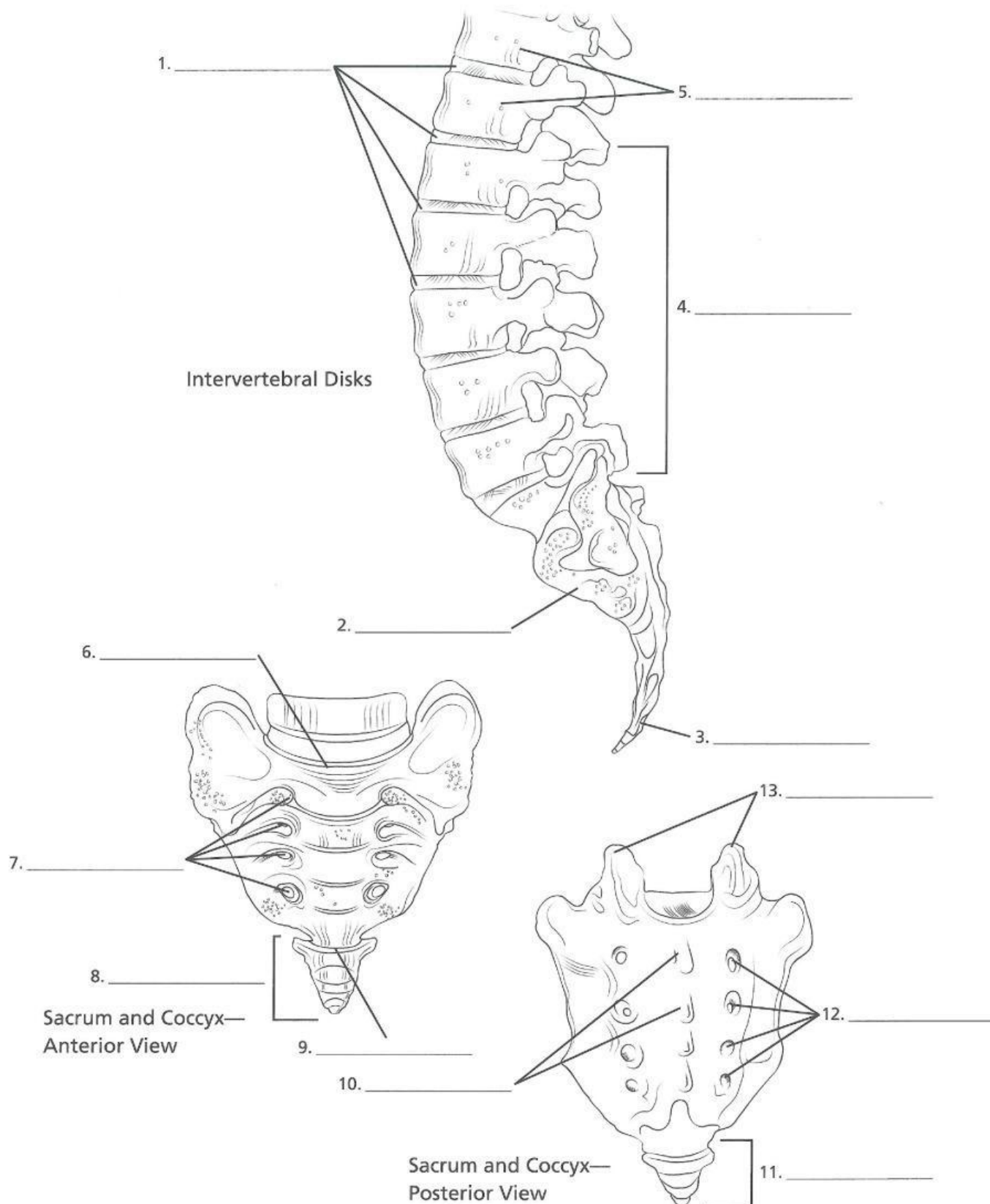




Answers

1. Intervertebral disk, 2. Sacrum, 3. Coccyx, 4. Lumbar vertebrae, 5. Thoracic vertebrae, 6. Sacral crest and spinous tubercles, 7. Superior articular processes (facets), 8. Coccyx, 9. Sacrospinous ligament, 10. Median sacral crest and spinous tubercles, 11. Coccyx, 12. Posterior sacral foramina, 13. Superior articular processes (facets)