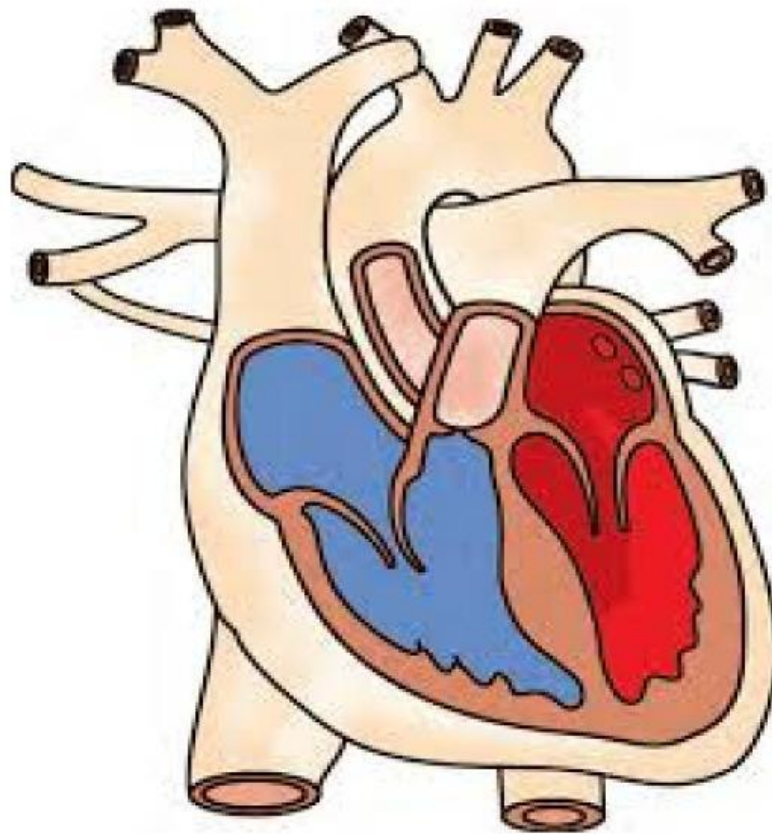




Left atrium

Left Ventricle

Right Atrium

Right ventricle

Aorta

Superior venacava

Inferior venacava