Central Nervous System



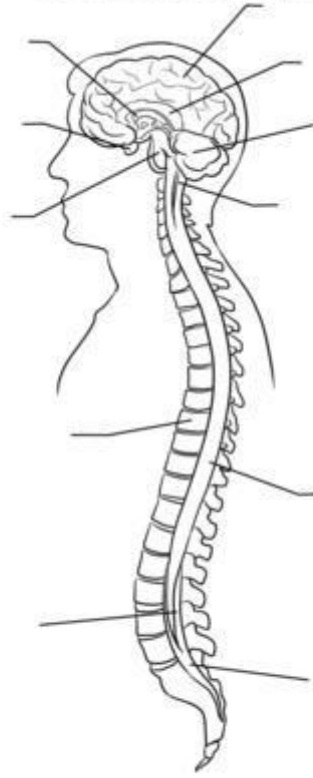

Word Bank

Body of Fornix Cerebellum Callosum Pons Varolii
Brain Stem Cerebrum Dura Mater Spinal Cord
Cauda Equina Pia Mater Vertebral Column

LIVEWORKSHEETS