The Vocal Tract



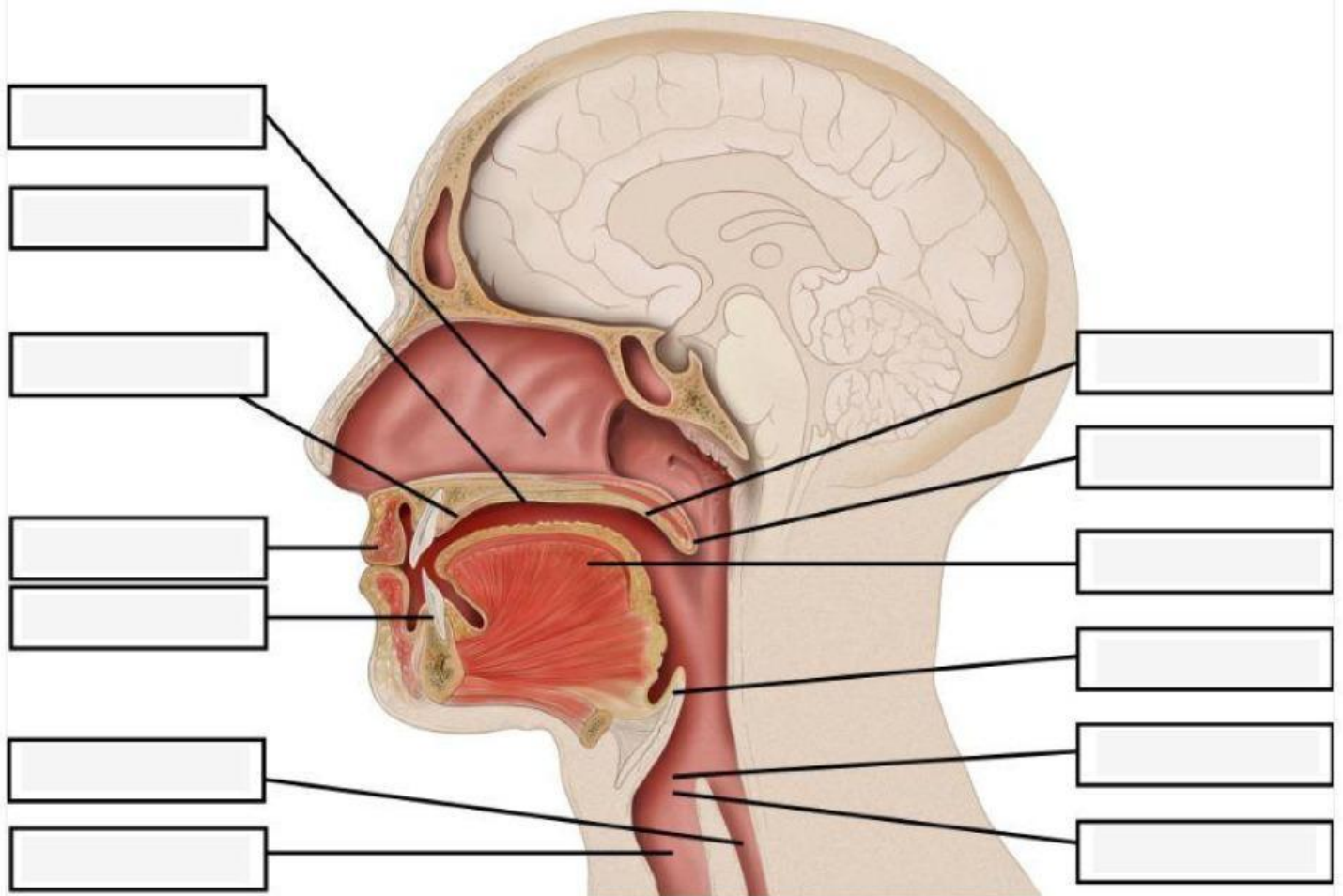

Hard palate

Soft palate

Lips

Tongue

Epiglottis

Nasal cavity

Uvula

Glottis

Esophagus

Teeth

Trachea

Alveolar ridge

Vocal Cords