## APARELL RESPIRATORI

|           |              |
|-----------|--------------|
| TRÀQUEA   | PULMÓ        |
| BRONQUIS  | BRONQUÍOLS   |
| DIAFRAGMA | FOSES NASALS |



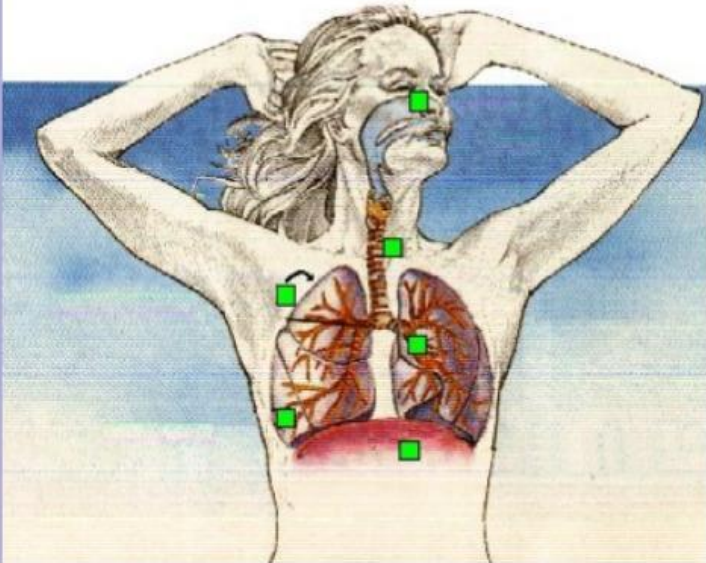

## APARELL EXCRETOR

|                   |               |
|-------------------|---------------|
| RONYÓ             | ARTÈRIA RENAL |
| URÈTER            | VENA RENAL    |
| BUFETA DE L'ORINA | URETRA        |

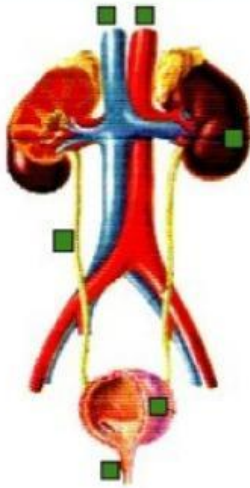

## APARELL REPRODUCTOR

Busca el nom de vuit òrgans de l'aparell reproductor.

|   |   |   |   |   |   |   |   |   |
|---|---|---|---|---|---|---|---|---|
| T | R | O | M | P | E | S | X | T |
| L | E | G | J | E | I | E | O | D |
| U | V | U | T | N | S | R | W | C |
| T | E | S | T | I | C | L | E | W |
| E | A | R | R | S | W | Q | Z | J |
| R | T | A | E | B | M | W | J | D |
| B | V | A | G | I | N | A | U | Q |
| O | Y | V | U | L | V | A | Q | E |

## APARELL CIRCULATORI



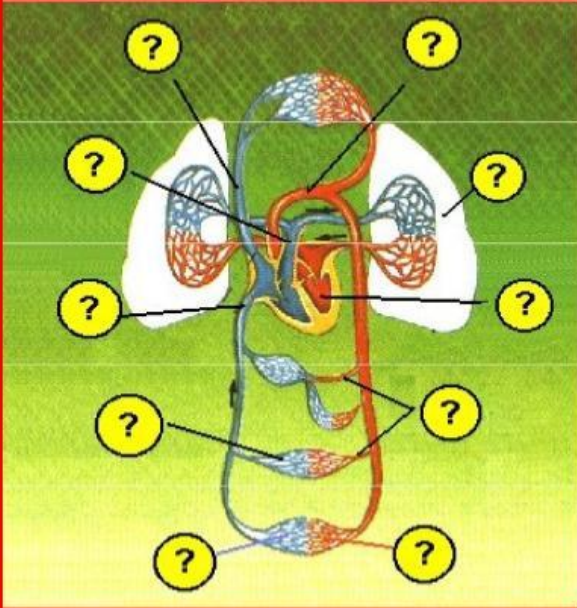

|                  |                    |
|------------------|--------------------|
| PULMÓ            | ARTÈRIES           |
| COR              | VENA CAVA SUPERIOR |
| ARTERIA PULMONAR | SANG AMB CO2       |
| ARTÈRIA AORTA    | CAPIL·LARS         |
| SANG AMB O2      | VENA CAVA INFERIOR |

## APARELL LOCOMOTOR

|           |           |
|-----------|-----------|
| Clavícula | Carps     |
| Húmer     | Cúbit     |
| Dits      | Omòplat   |
| Radi      | Metacarps |



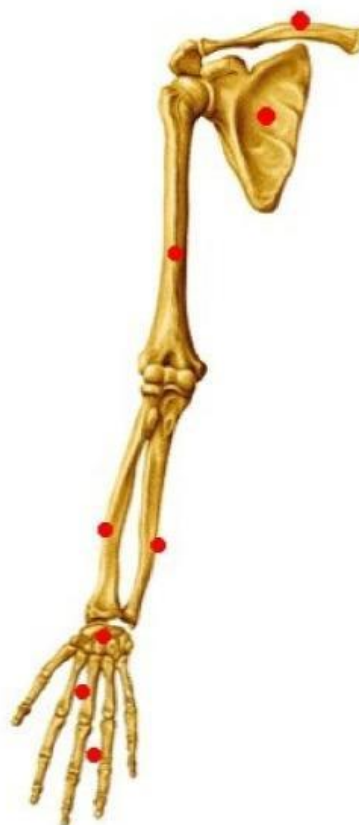

|          |        |
|----------|--------|
| TARS     | PERONÉ |
| FÉMUR    | RÒTULA |
| METATARS | COXAL  |
| TÍBIA    | DITS   |





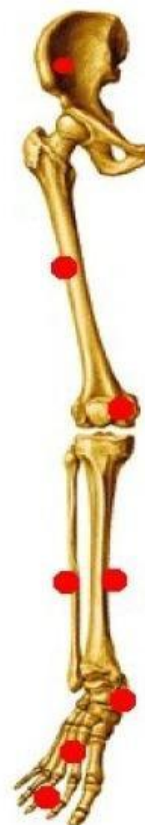

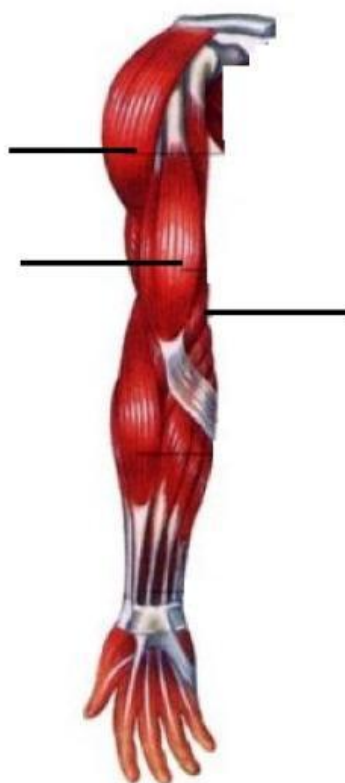

|                 |
|-----------------|
| <b>Deltoide</b> |
| <b>Bíceps</b>   |
| <b>Tríceps</b>  |



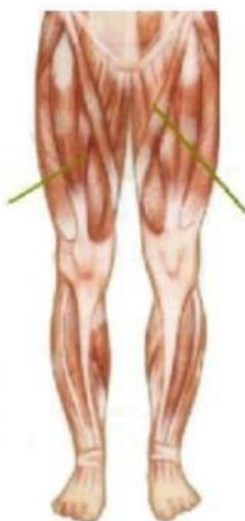

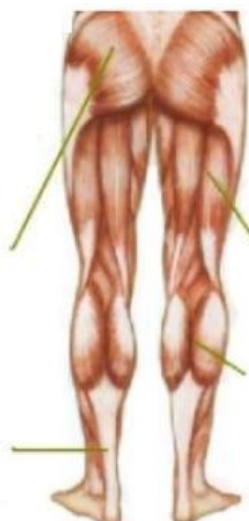

|                        |                  |
|------------------------|------------------|
| <b>Quadriceps</b>      | <b>Glutis</b>    |
| <b>Isquiotibials</b>   | <b>Abductors</b> |
| <b>Tendó d'Aquiles</b> | <b>Bessons</b>   |