MUSCLES OF THE BODY

calf muscles orbicular deltoid biceps pectoral serratus
jaw muscle sternocleidomastoid triceps abdominal quadriceps
oblique



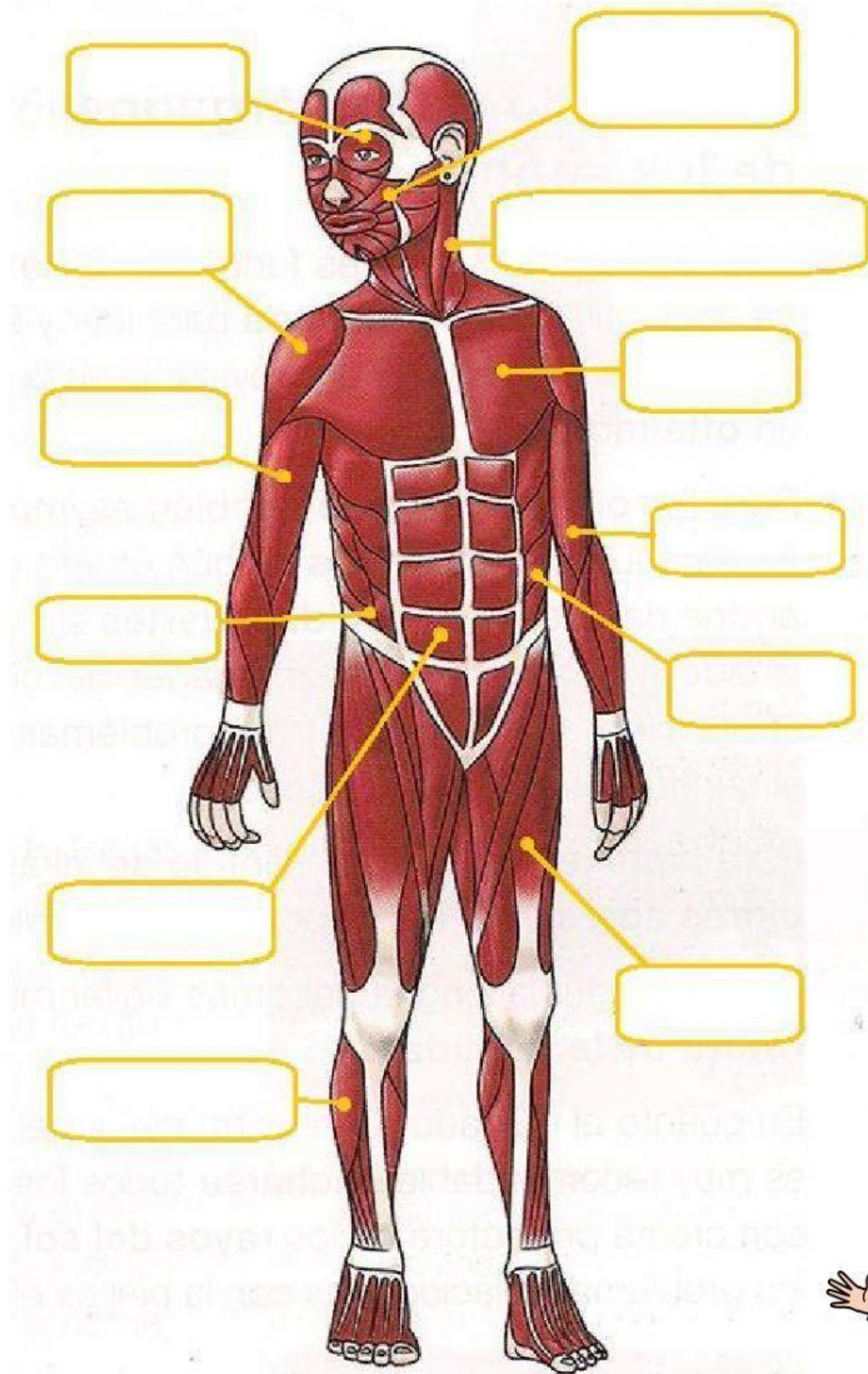

BONES OF THE BODY

patella

ulna

radius

cranium

clavicle

humerus

ribs

sternum

pelvis

femur

fibula

tibia

