L'aparell locomotor

L'esquelt



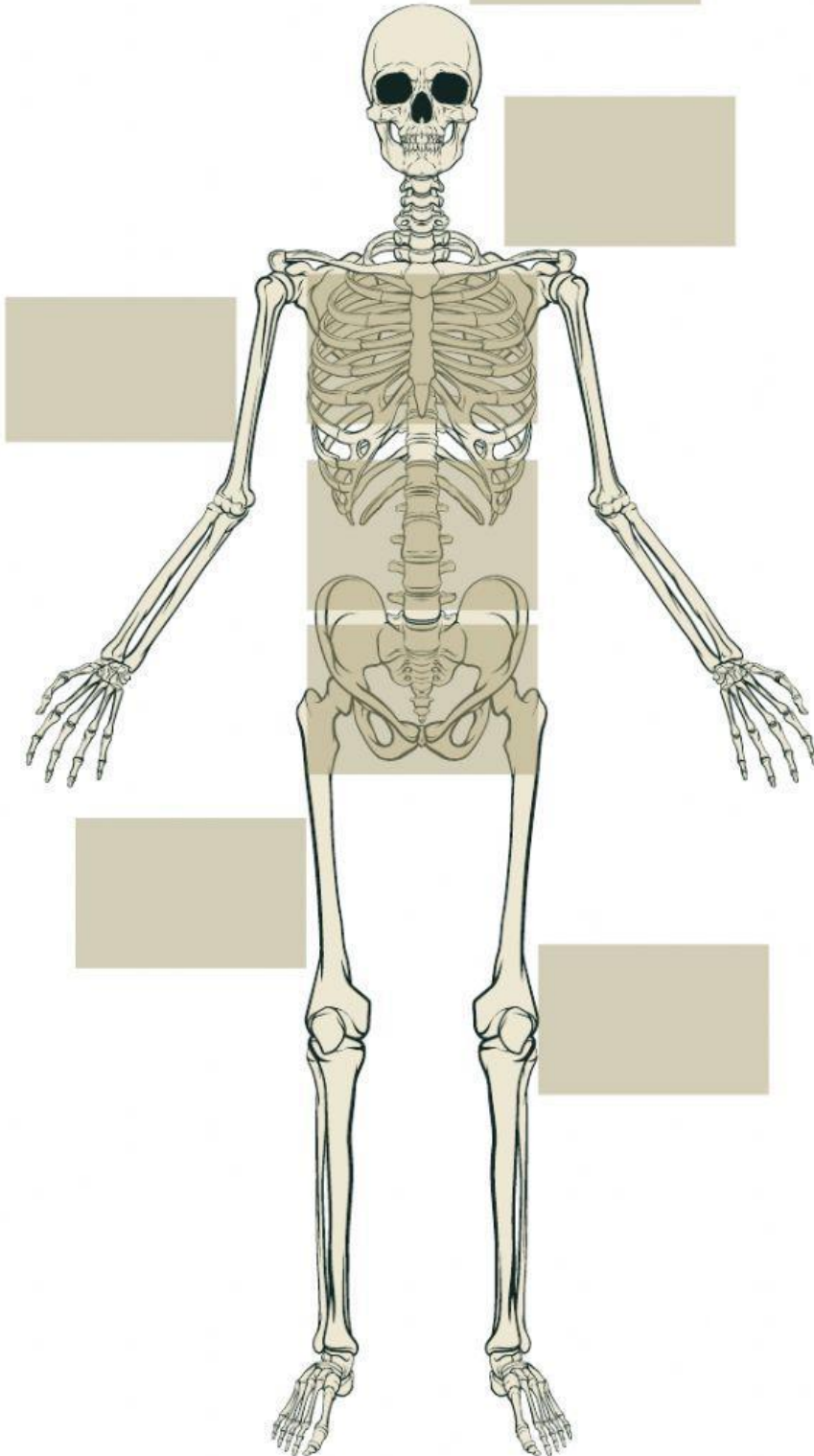

crani

clavícula

fèmur

rótula

costelles

húmer

coxal

columna
vertebral