Skeletal System



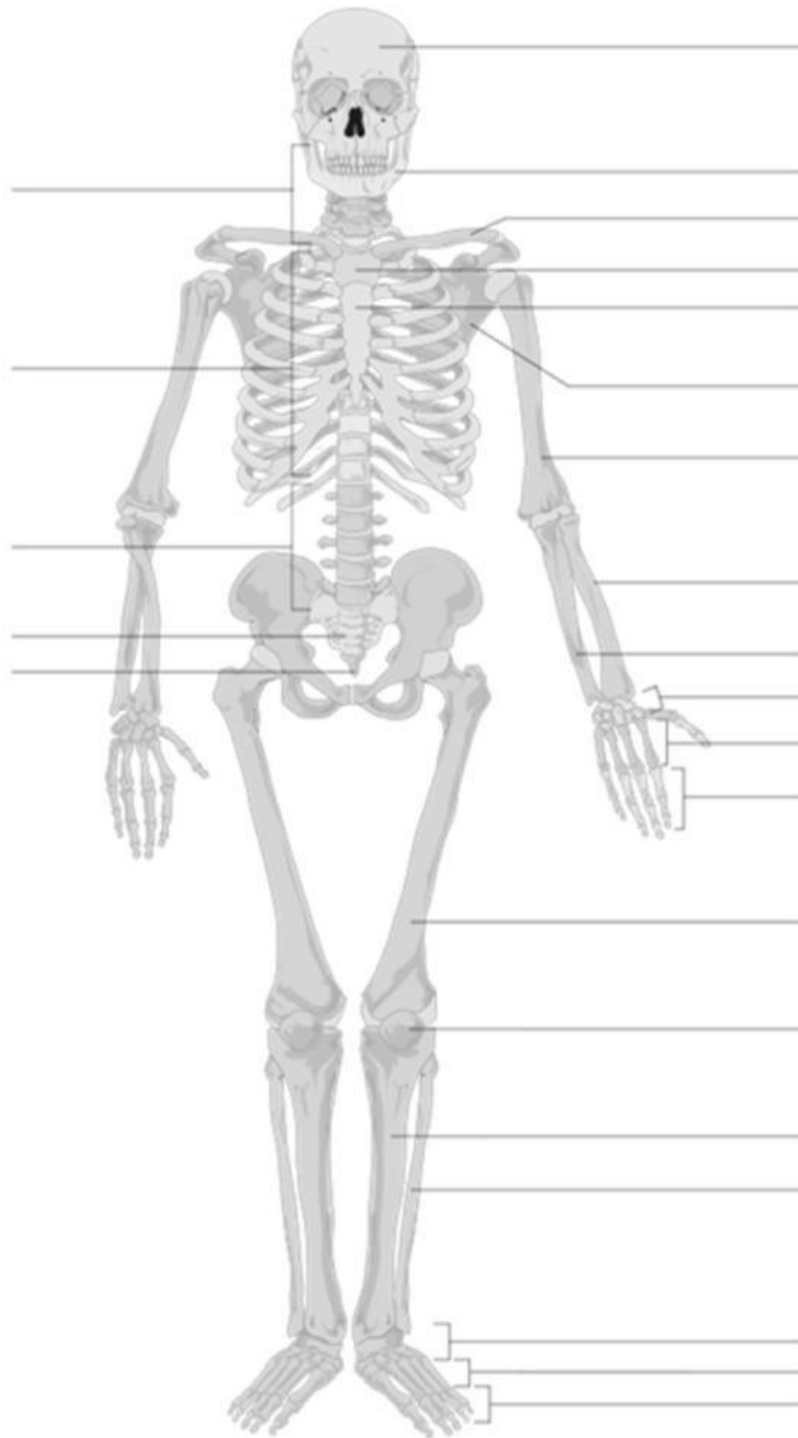

coccyx, scapula, metatarsals, cranium, radius, carpals, sternum, fibula, ribs, humerus, thoracic vertebrae, pelvic girdle, mandible, sacrum, lumbar vertebrae, ulna, phalanges (use twice), femur, manubrium, clavicle, cervical vertebrae, metacarpals, tarsals, patella, tibia