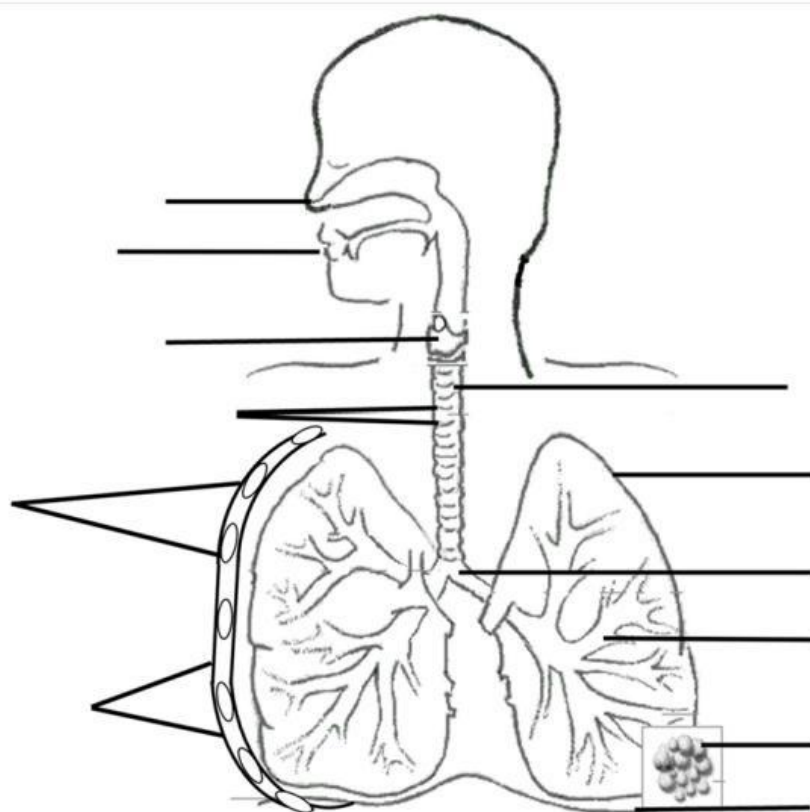




Mouth
Alveolus
Nose
Trachea
Lung
Bronchus
Rings of cartilage
Larynx
Bronchiole
Ribs
Diaphragm
Intercostal
muscles