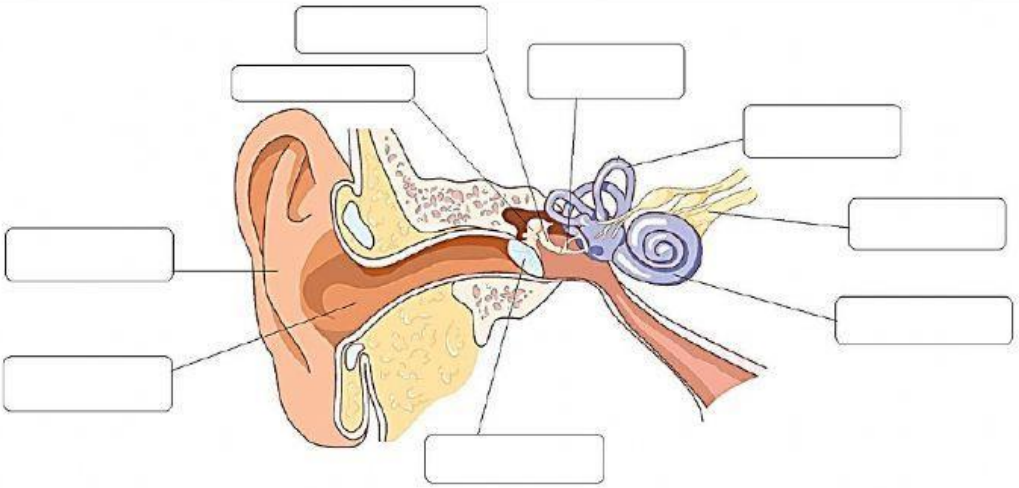
NAME:_____ DATE:_____

DIAGRAM OF THE HUMAN EAR



Semi-circular canals

Pinna

Cochlea

Incus/Anvil

Ear canal

Malleus/Hammer

Auditory nerve

Stapes/Stirrup

Ear drum

LIVEWORKSHEETS