Aparato locomotor



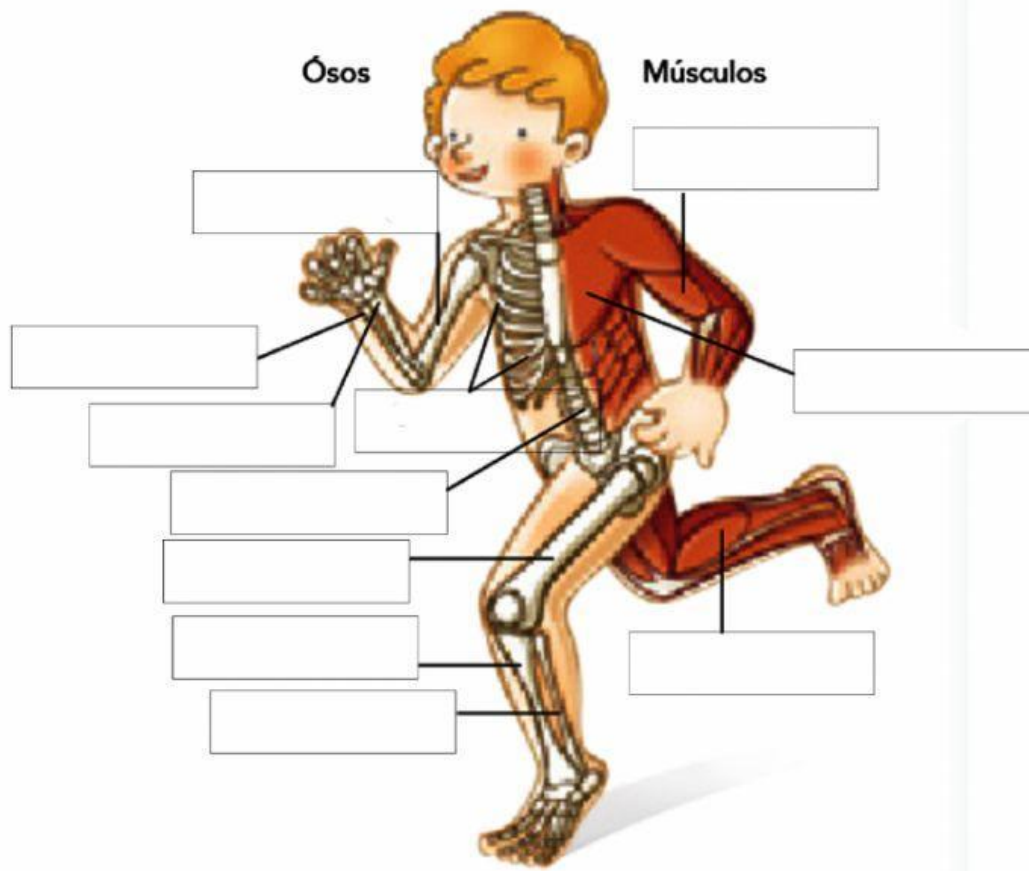

Xemelgos

Columna vertebral

Peroné

Radio

Fémur

Costelas

Peitoral

Cúbito

Bíceps

Úmero

Tibia