

External Eye Anatomy

CORNEA

EYELASHES

PUPIL

IRIS

EYELID

EYEBROW



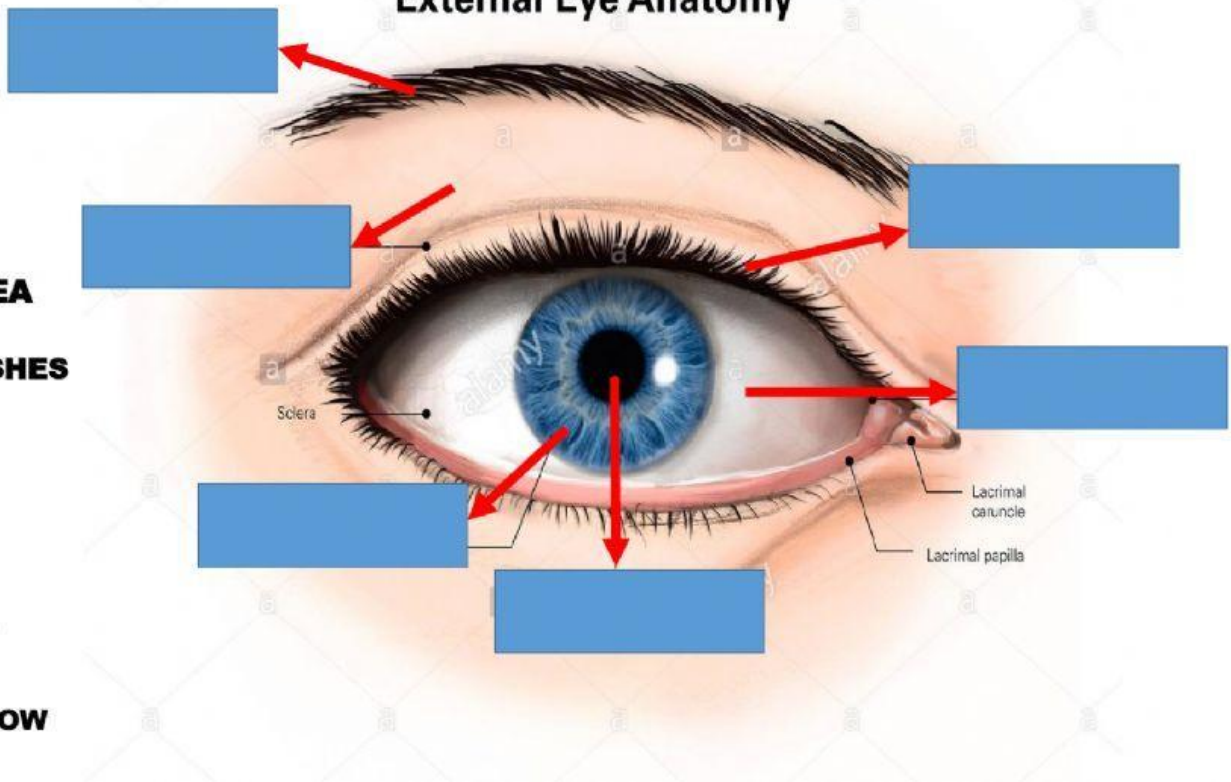

CORNEA

IRIS

LENS

PUPIL

RETINA

OPTIC NERVE

