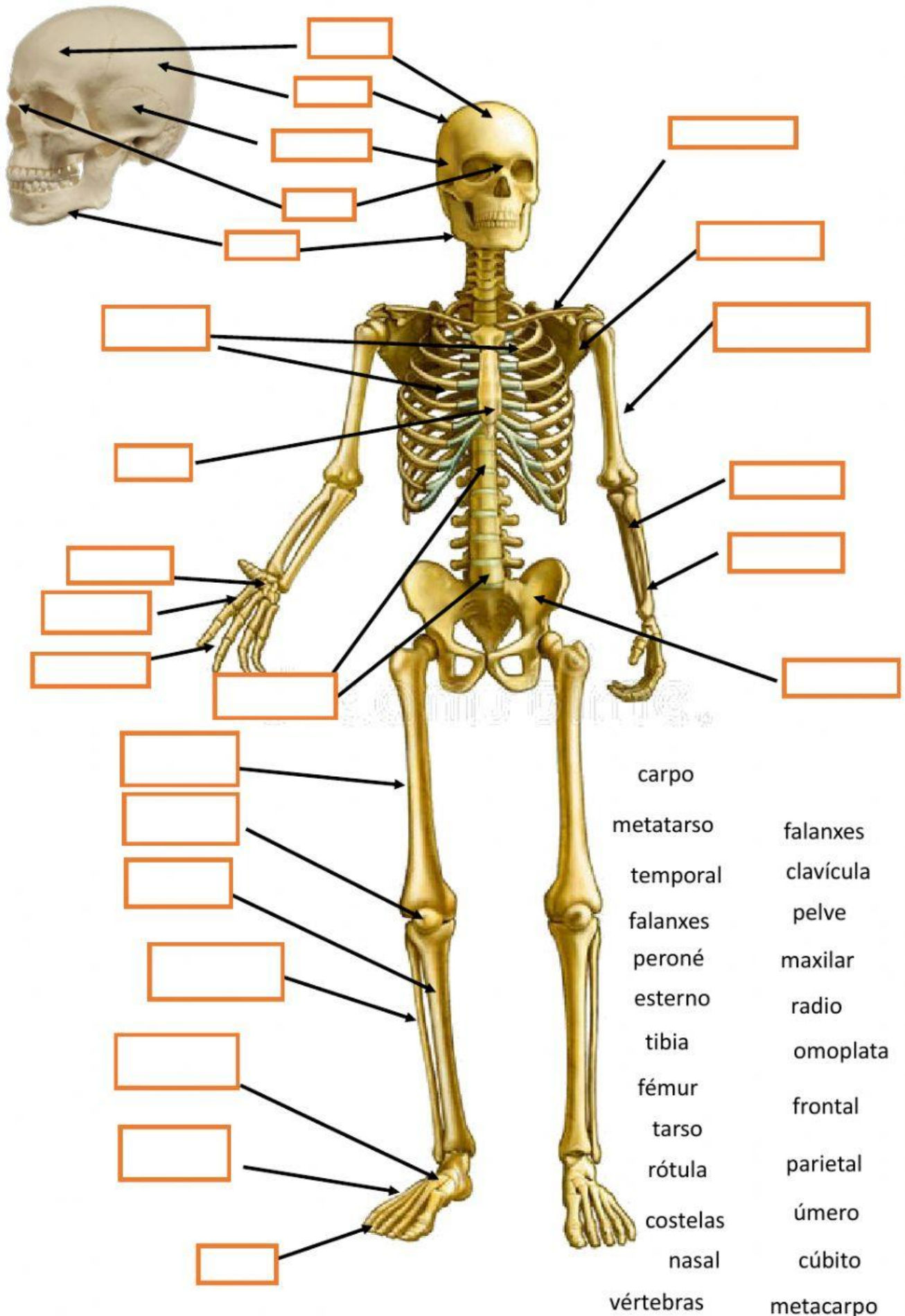
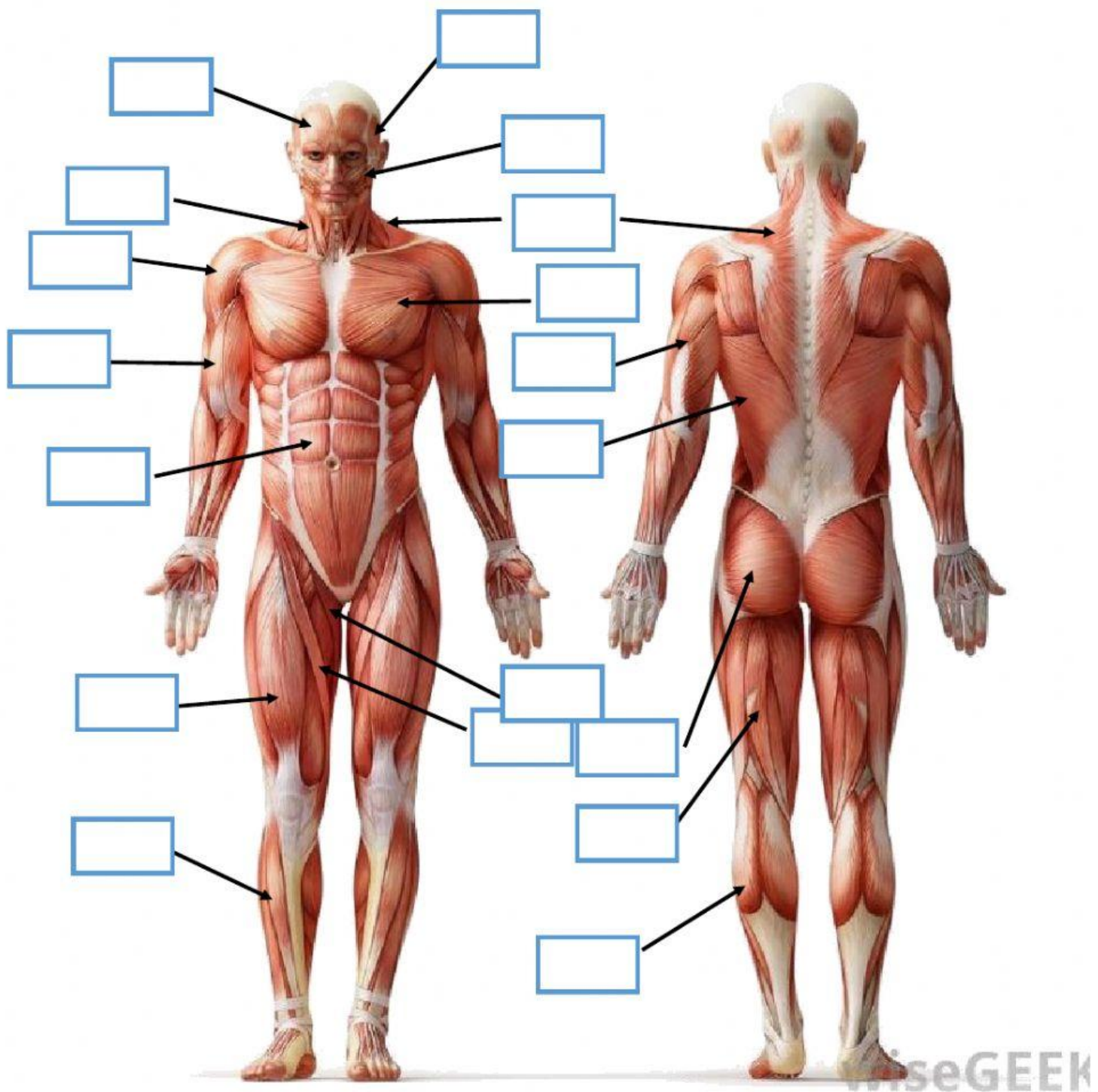






abdominais	pectoral	xemelgo	dorsal	sartorio	cuadricéps
esternocleidomastoideo	bicéps	deltoide	tibial anterior	trapecio	
temporal	frontal	maseter	adutores	isquiotibiais	tríceps glúteos