

BONES AND JOINTS

PELVIS

RIBS

SKULL

KNEE

ELBOW

FEMUR

RADIUS

ANKLE

THE SKELETON



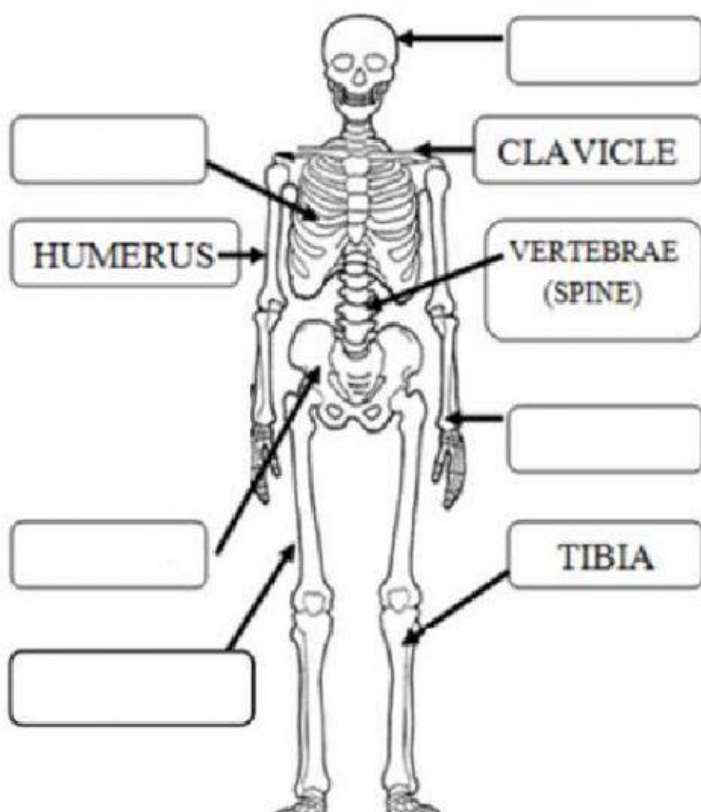

JOINTS

