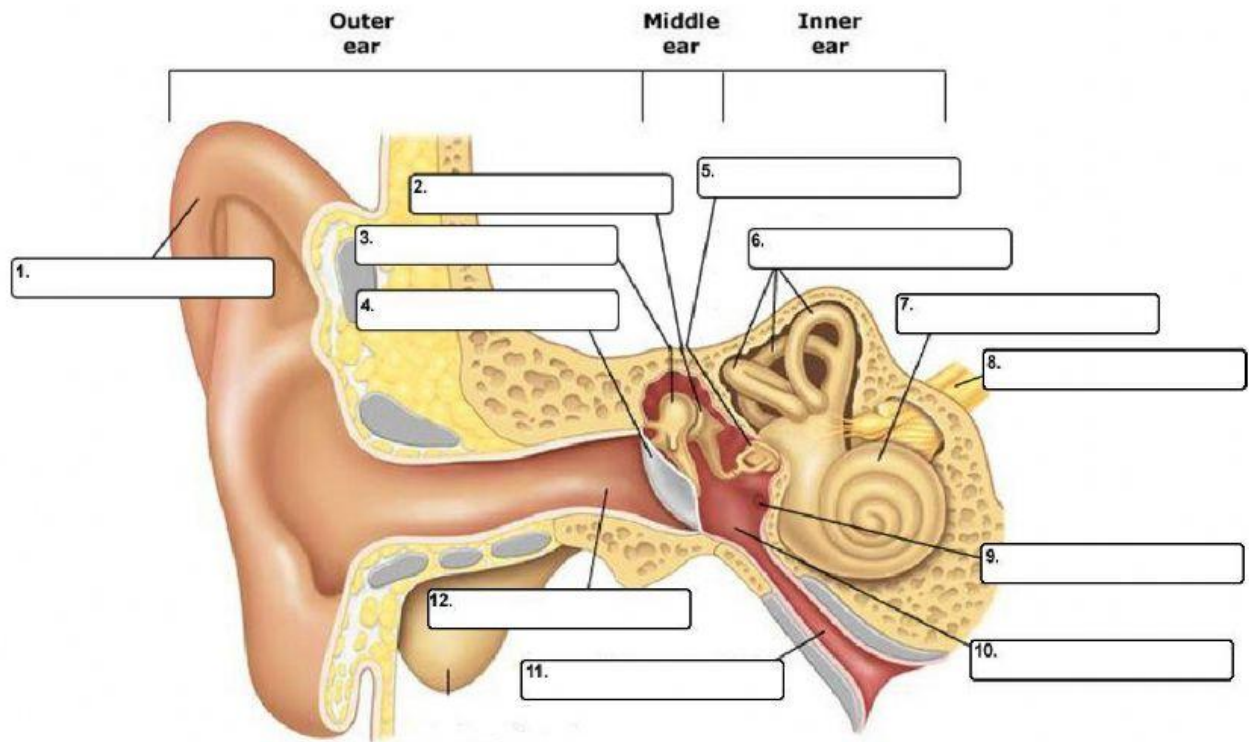




Pinna	Ear drum	Ear canal	Malleus	Incus	Stapes
Auditory nerve	Cochlea	Semicircular canals	Eustachian tube	Tympanum cavity	Round window