E. Intestines





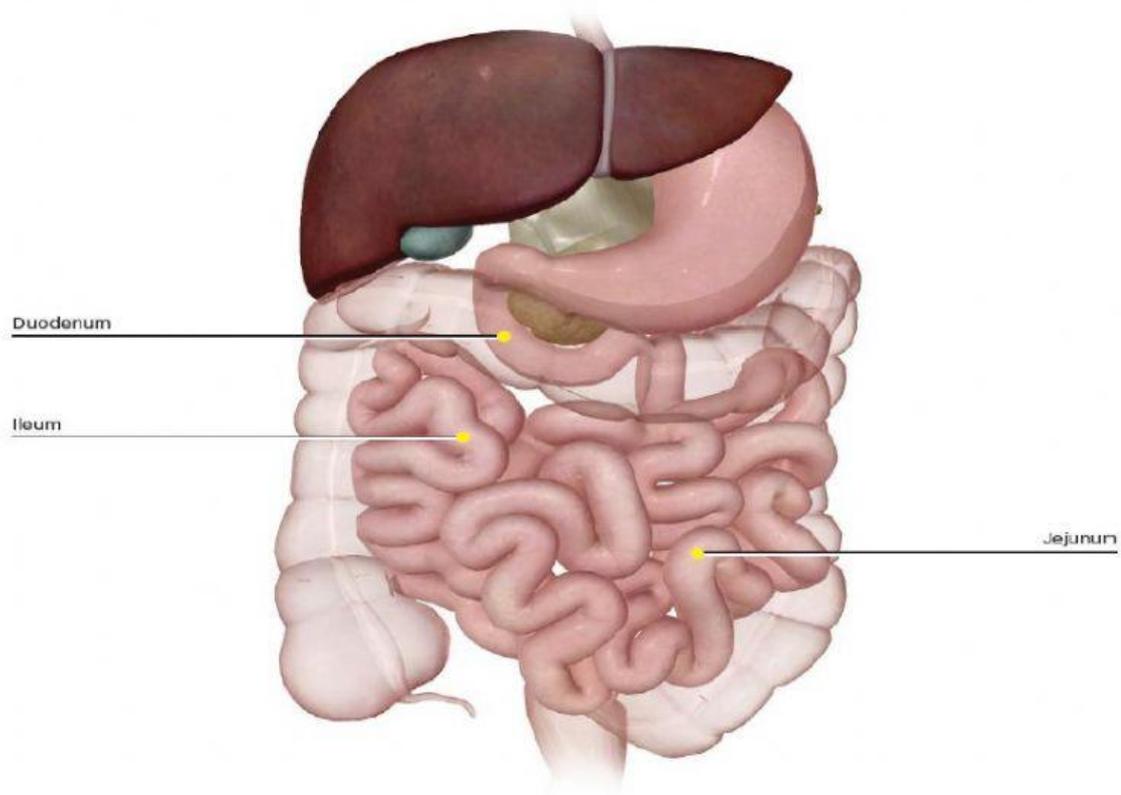

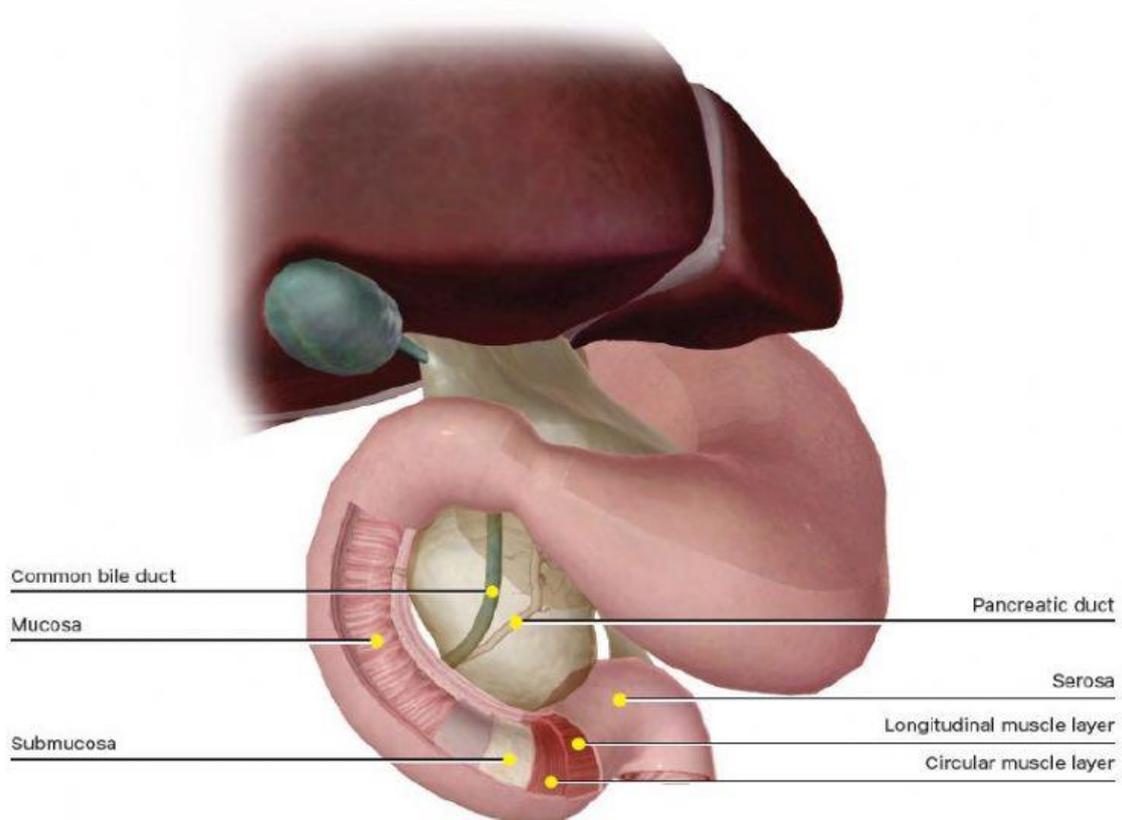

Describe the following

a. **Serosa**

b. **Longitudinal muscle layer**

c. **Circular muscle layer**

d. **Submucosa**

e. **Mucosa**

4. Which is the shortest section of the small intestine?

5. Which is the longest section of the small intestine?





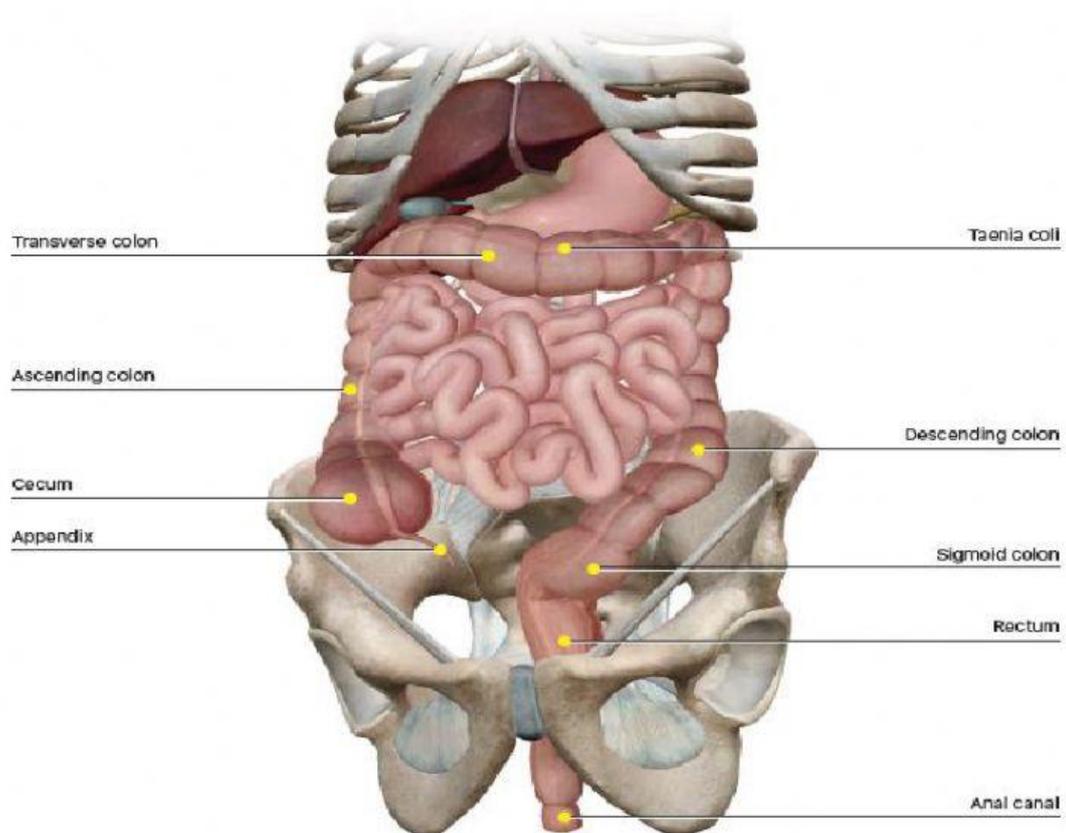

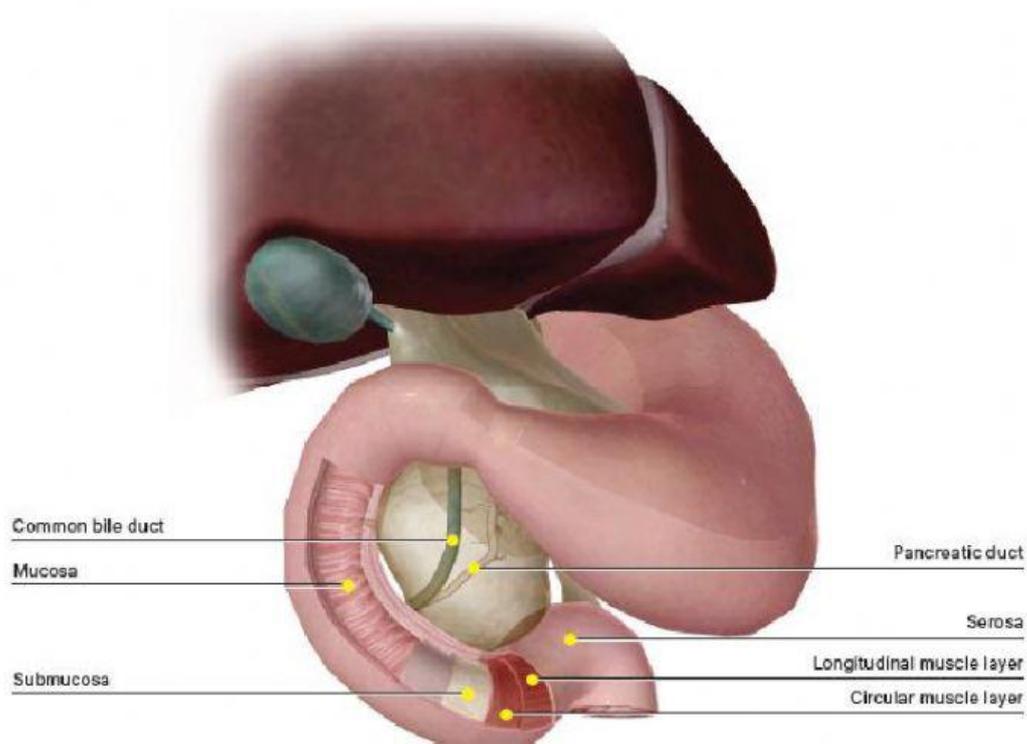

Describe the following

a. **Serosa**

b. **Longitudinal muscle layer**

c. **Circular muscle layer**

d. **Submucosa**

e. **Mucosa**

4. Which is the shortest section of the small intestine?

5. Which is the longest section of the small intestine?



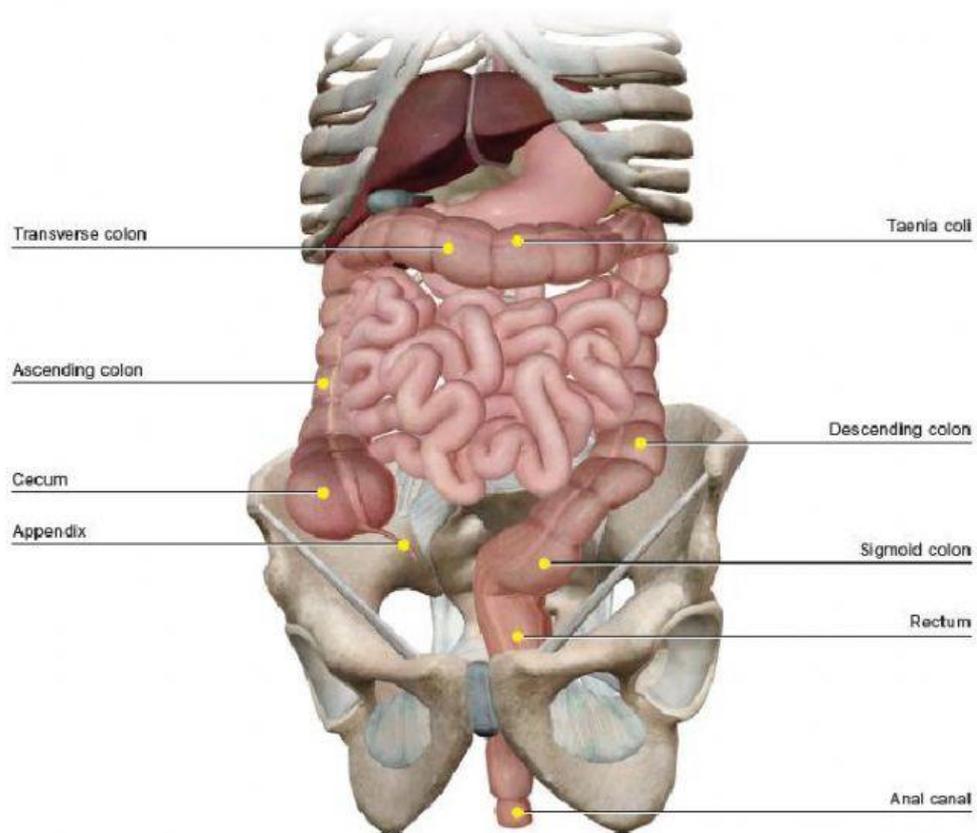

Describe the following

a. **Cecum**

b. **Appendix**

c. **Ascending colon**

d. **Transverse colon**

e. **Descending colon**

f. **Sigmoid colon**

g. **Rectum**

h. **Anal canal**

8. Bands of smooth muscle called **taenia coli** extend along the surface of the large intestine. What is the function of the taenia coli?

9. The transverse colon is aligned with the greater _____ of the stomach.