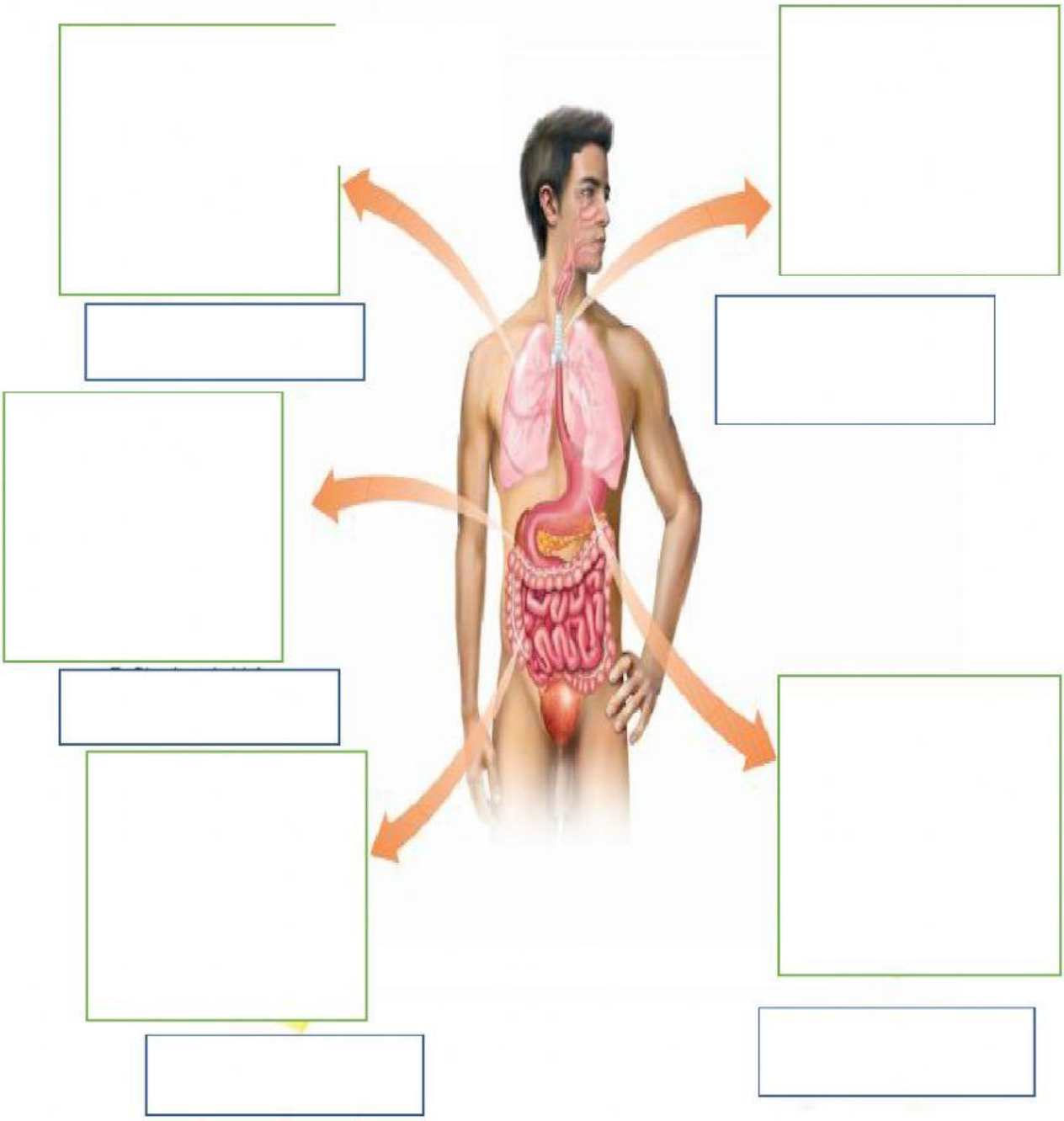
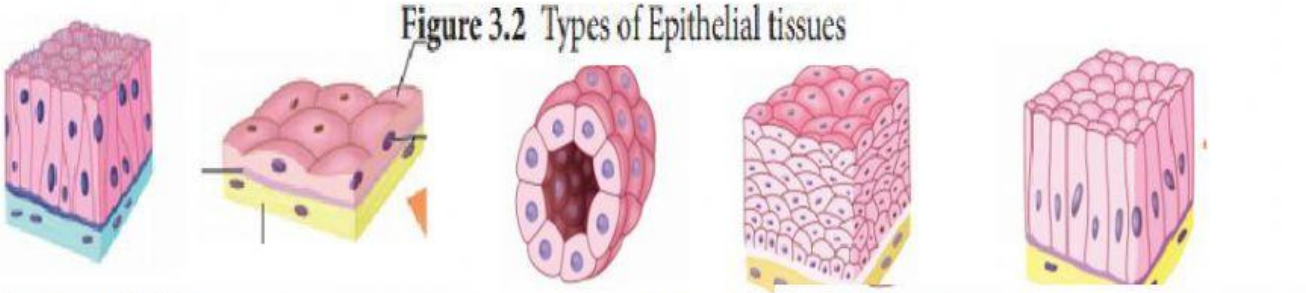


Figure 3.2 Types of Epithelial tissues



A. Simple squamous epithelium (air sacs of the lung)

D. Pseudostratified ciliated columnar epithelium (respiratory tract)

C. Simple columnar epithelium (intestine)

B. Simple cuboidal epithelium (kidney)

E. Stratified squamous epithelium (esophagus)

LIVEWORKSHEETS