Human Heart



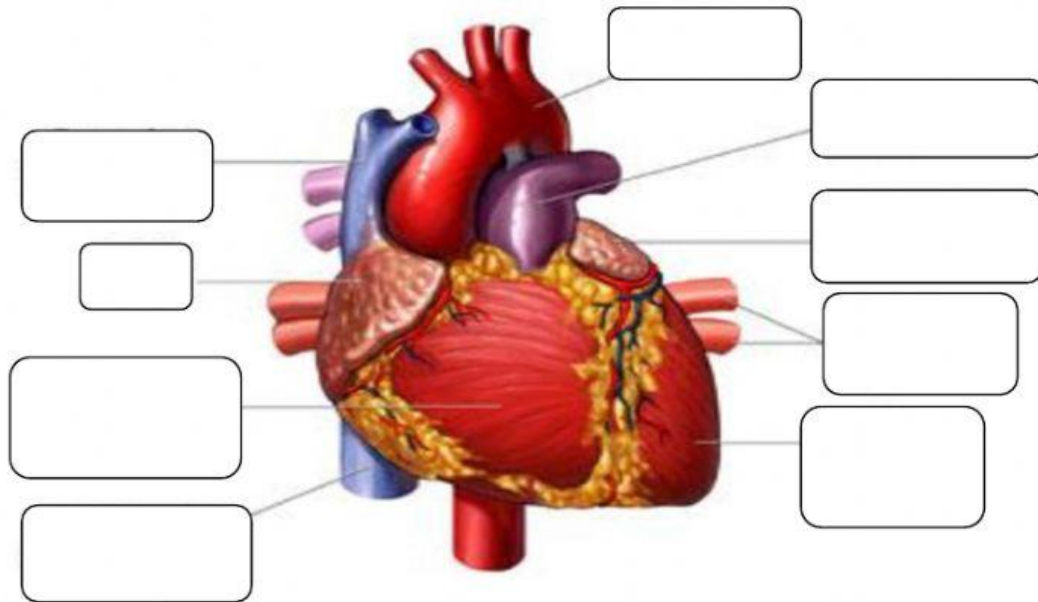

Superior vena cava

aorta

Left atrium

pulmonary trunk

Right atrium

pulmonary veins

Right ventricle

left ventricle

Inferior vena cava