THE SENSE OF HEARING



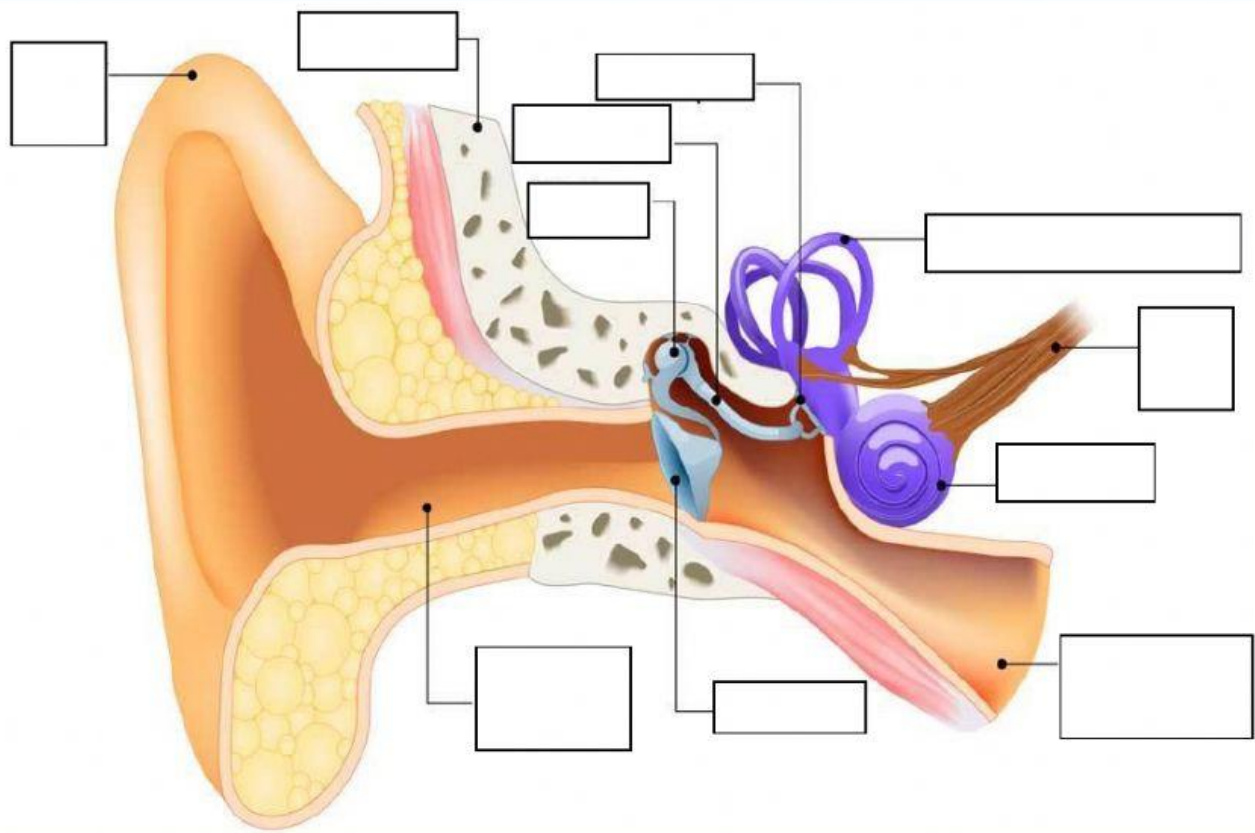

Outer ear

Incus

Semicircular
canals

Bone

Malleus

Nerve fibers

Ear canal

Eardrum

Cochlea

Stapes

Eutachian tube