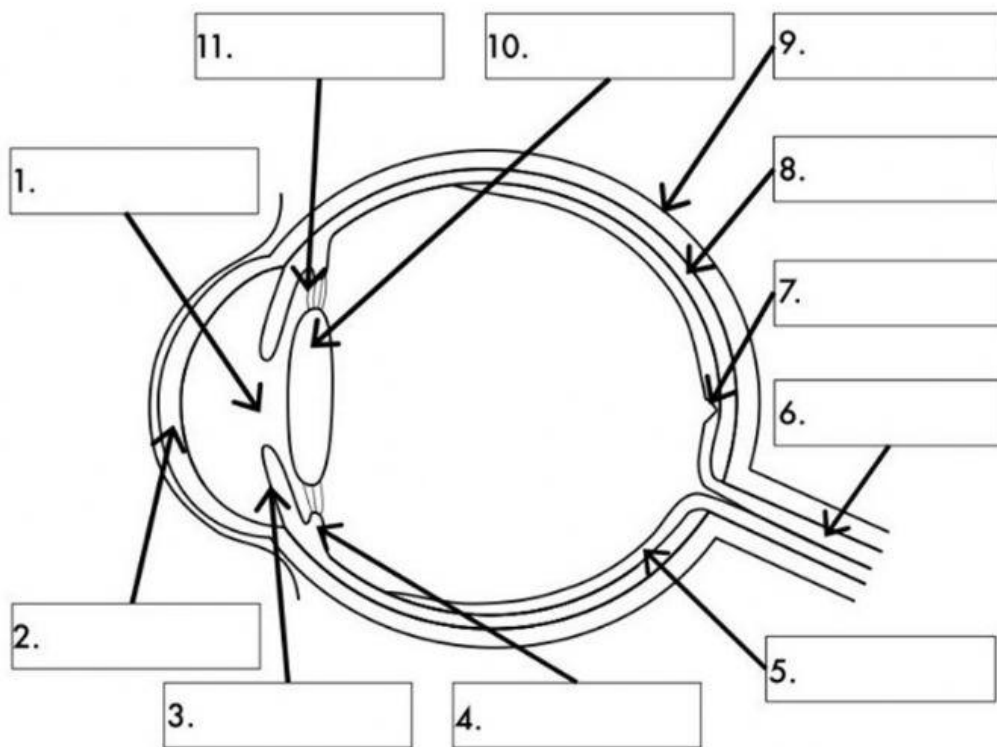




Structure in the eye

cornea

pupil

retina

optic nerve

fovea

ciliary muscle

suspensory ligaments

lens

iris

choroid layer

sclera